Ct Cross Sectional Anatomy



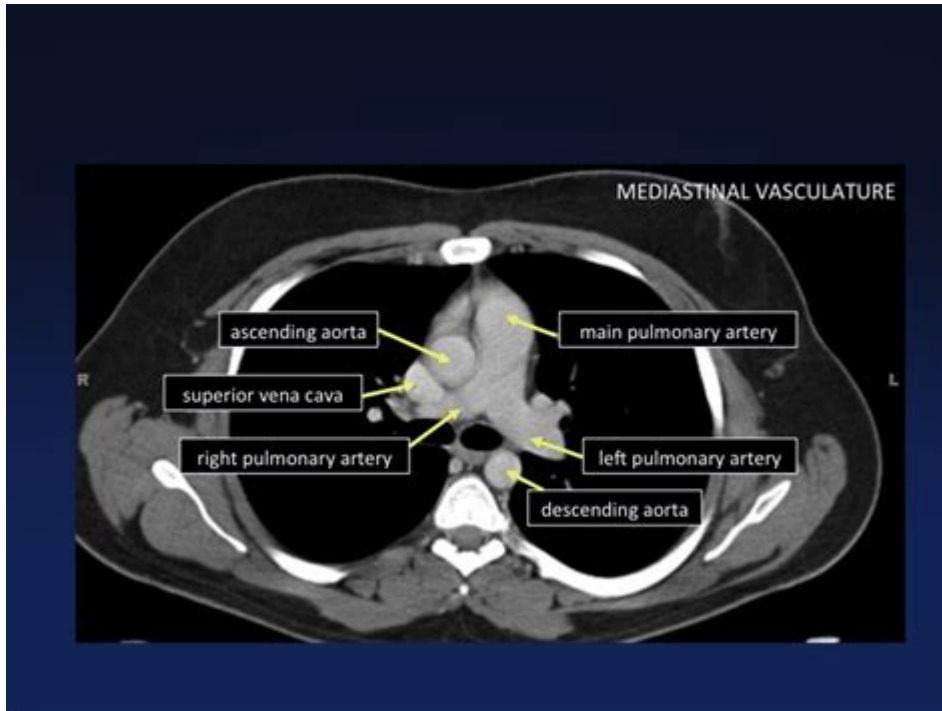

CT Cross-Sectional Anatomy: A Comprehensive Guide

Introduction:

Delving into the human body has never been easier, thanks to advancements in medical imaging. Computed tomography (CT) scans provide incredibly detailed cross-sectional views, revolutionizing our understanding of anatomy. This comprehensive guide will explore the fascinating world of CT cross-sectional anatomy, explaining how these images are created, what they reveal, and their vital role in medical diagnosis and treatment. We'll unpack the key anatomical structures visible on CT scans and highlight their significance in various clinical contexts. Prepare to embark on a visual journey through the human body, layer by layer.

H2: Understanding CT Scan Technology and Image Acquisition

CT scans utilize X-rays to create detailed cross-sectional images of the body. Unlike traditional X-rays, which produce a single, superimposed image, a CT scanner rotates around the patient, taking multiple X-ray images from various angles. Powerful computers then reconstruct these images into a series of "slices," providing a three-dimensional perspective. The process is relatively quick and non-invasive, although patients are exposed to a small amount of ionizing radiation. The resulting images offer exquisite detail, allowing clinicians to visualize internal organs, bones, blood vessels, and soft tissues with unprecedented clarity.

H2: Key Anatomical Structures Visualized on CT Cross-Sectional Images

CT scans excel at visualizing a wide range of anatomical structures. Let's examine some key areas:

H3: The Skeletal System:

CT is exceptionally effective at imaging bones. It reveals fine details of bone structure, including fractures, tumors, infections (osteomyelitis), and degenerative changes like osteoarthritis. The high resolution allows for precise measurements of bone density and the identification of subtle abnormalities often missed on conventional X-rays.

H3: The Nervous System:

CT scans provide valuable information about the brain, spinal cord, and peripheral nerves. They are frequently used to diagnose strokes, brain hemorrhages, tumors, and other neurological conditions. The ability to visualize the intricate structures of the brain and spinal canal makes CT an essential tool in neurosurgical planning.

H3: The Cardiovascular System:

While not as detailed as angiography, CT can visualize major blood vessels, including the aorta and its branches. It can detect aneurysms, stenosis (narrowing of blood vessels), and emboli (blockages). Contrast agents can enhance visualization of blood vessels, further improving diagnostic accuracy.

H3: The Respiratory System:

CT scans are invaluable in evaluating lung pathology. They reveal abnormalities such as pneumonia, lung cancer, pulmonary embolism (blood clots in the lungs), and emphysema. High-resolution CT scans are particularly useful for detecting early stages of lung disease.

H3: The Gastrointestinal System:

CT can visualize organs like the liver, spleen, pancreas, kidneys, and intestines. It is effective in detecting masses, abscesses, and other abnormalities within these organs. Contrast agents can enhance visualization of the gastrointestinal tract.

H2: Clinical Applications of CT Cross-Sectional Anatomy

The applications of CT cross-sectional anatomy are vast and ever-expanding. They include:

Trauma assessment: Identifying fractures, internal bleeding, and other injuries after accidents.

Cancer diagnosis and staging: Detecting tumors and determining their size and extent.

Guiding biopsies and other procedures: Providing precise anatomical information for minimally invasive interventions.

Monitoring disease progression: Tracking the response of tumors or other conditions to treatment.

Pre-operative planning: Helping surgeons visualize anatomical structures before surgery.

H2: Advantages and Limitations of CT Cross-Sectional Anatomy

While CT scans offer many advantages, it's crucial to acknowledge their limitations.

Advantages:

- High resolution and detailed images
- Wide range of applications
- Relatively fast scan time
- Widely available

Limitations:

- Exposure to ionizing radiation
- Contrast agents can cause allergic reactions in some individuals
- Costly compared to some other imaging modalities
- May not be suitable for all patients (e.g., those with severe kidney disease)

Conclusion:

CT cross-sectional anatomy provides a powerful window into the human body, offering unparalleled detail and insights into various anatomical structures and pathological conditions. Its widespread use in medical diagnosis and treatment underscores its importance in modern healthcare. By understanding the principles of CT technology and the specific anatomical features visible on these scans, healthcare professionals can make more informed decisions, leading to improved patient care.

FAQs:

1. Is a CT scan painful? Generally, CT scans are painless. You may experience some discomfort from lying still for the duration of the scan.
2. How long does a CT scan take? The scan itself usually takes only a few minutes, but the overall appointment may take longer due to preparation and post-scan procedures.
3. What are the risks associated with a CT scan? The main risk is exposure to ionizing radiation, although the amount is generally low. There is also a small risk of allergic reaction if contrast dye is used.
4. What should I do to prepare for a CT scan? Your doctor will provide specific instructions, but generally, you may need to fast for several hours before the scan and may need to remove metal objects.
5. How long does it take to get the results of a CT scan? The time it takes to receive your results varies depending on the facility and the complexity of the scan. Your doctor will inform you of the expected timeframe.

ct cross sectional anatomy: Cross-Sectional Anatomy for Computed Tomography Michael L. Farkas, 2012-12-06 The clinical acceptance of computed anatomic cross-sections. Schematic line tomography (CT) as an integral part of our drawings are also generously used to illustrate diagnostic armamentarium was based on its illustrate particularly complex anatomic re ability to display cross-sectional anatomy gions and help the reader obtain a correct with near anatomic precision. However, perspective on these more difficult regions. the radiologist must first be knowledgeable The book successfully presents a clear per of the complexities of normal anatomy be spective on the

anatomy we see daily in fore he can truly make full use of this tech using cross-sectional imaging techniques. nology. This book will prove useful as a learning Michael Farkas has truly made our task guide for the uninitiated, and as a refer as radiologists easier. As noted in the ence for the more experienced. Either preface, the book carefully correlates rep way, it is an important contribution to our resentative CT slices with corresponding literature. Elliot K. Fishman, M.D.

ct cross sectional anatomy: *Cross-sectional Human Anatomy* David Dean, Thomas E. Herbener, 2000 Featuring full color cross-sectional images from The Visible Human Pro ject, this new atlas is co-authored by a radiologist and includes orie ntation drawings with corresponding MRIs and CTs. Thus students can un derstand the relationship between anatomy and how it is represented in these imaging modalities. The text includes 100 full color tissue ima ges, 200 line drawings, and 200 magnetic resonance and computed tomogr aphy images. Images are labeled with numbers; the key is on a separate two-page spread to facilitate self-testing.

ct cross sectional anatomy: Sectional Anatomy by MRI/CT Georges Y. El-Khoury, Ronald Arly Bergman, William J. Montgomery, 1990

ct cross sectional anatomy: *Sectional Anatomy by MRI and CT E-Book* Mark W. Anderson, Michael G Fox, 2016-01-22 The highly anticipated 4th edition of this classic reference is even more relevant and accessible for daily practice. A sure grasp of cross sectional anatomy is essential for accurate radiologic interpretation, and this atlas provides exactly the information needed in a practical, quick reference format. - Expert Consult eBook version included with purchase. This enhanced eBook experience allows you to search all of the text, figures, images, and references from the book on a variety of devices - Color-coded labels for nerves, vessels, muscles, bone tendons, and ligaments facilitate accurate identification of key anatomic structures - Scroll and zoom capabilities on photos in the accompanying eBook version enable easier accessibility during interpretation sessions and real-time resident education - Carefully labeled MRIs for all body parts, as well as schematic diagrams and concise statements, clarify correlations between bones and tissues - CT scans for selected body parts enhance anatomic visualization - More than 2,300 state-of-the-art images can be viewed in three standard planes: axial, coronal, and sagittal - Expert Consult eBook version included with purchase. This enhanced eBook experience allows you to search all of the text, figures, images, and references from the book on a variety of devices. - Color-coded labels for nerves, vessels, muscles, bone tendons, and ligaments facilitate accurate identification of key anatomic structures. - Scroll and zoom capabilities on photos in the accompanying eBook version enable easier accessibility during interpretation sessions and real-time resident education. - Carefully labeled MRIs for all body parts, as well as schematic diagrams and concise statements, clarify correlations between bones and tissues. - CT scans for selected body parts enhance anatomic visualization. - More than 2,300 state-of-the-art images can be viewed in three standard planes: axial, coronal, and sagittal.

ct cross sectional anatomy: *Human Sectional Anatomy* Harold Ellis, Bari M Logan, Adrian K. Dixon, 2009-09-25 First published in 1991, Human Sectional Anatomy set new standards for the quality of cadaver sections and accompanying radiological images. Now in its third edition, this unsurpassed quality remains and is further enhanced by some useful new material. As with the previous editions, the superb full-colour cadaver sections are compared with CT and MRI images, with accompanying, labelled line diagrams. Many of the radiological images have been replaced with new examples, taken on the most up-to date equipment to ensure excellent visualisation of the anatomy. Completely new page spreads have been added to improve the book's coverage, including images taken using multidetector CT technology, and some beautiful 3D volume rendered CT images. The photographic material is enhanced by useful notes, extended for the third edition, with details of important anatomical and radiological features.

ct cross sectional anatomy: Atlas of Human Cross-Sectional Anatomy Donald R. Cahill, Matthew J. Orland, Gary M. Miller, 1995-09-15 Atlas of Human Cross-Sectional Anatomy Third Edition Donald R. Cahill, Ph.D., Matthew J. Orland, M.D., and Gary M. Miller, M.D. Since its first publication a decade ago, Atlas of Human Cross-Sectional Anatomy has become a standard reference

for the interpretation of sectional images obtained with either computed tomography or magnetic resonance imaging. Now, this Third Edition has been substantially expanded and updated, offering entirely new sections on the major joints, as well as dozens of new images of the head obtained with the latest MR technology. This atlas presents detailed illustrations of anatomical cross-sections--meticulously drawn and labeled-- that are matched with high-quality CT or MR images or actual photographs of cadaver sections. Orientation diagrams appear on the corner of every page and show precisely where the slice was taken as well as the direction from which the slice is being viewed. The book covers the entire body, featuring: * Transverse sections of the thorax, abdomen, and male and female pelvis * Multiple views of the limbs * Sagittal, coronal, and angled orbitomeatal views of the head and neck * The spine in sagittal and axial planes * The knee and shoulder shown both coronally and sagittally Revised to reflect emerging trends in the medical imaging field as well as the latest advances in technology, *Atlas of Human Cross-Sectional Anatomy, Third Edition* is an important resource for anatomists, radiologists, and all practitioners who utilize CT or MR images. From reviews of the Second Edition: Overall, the images are of a high quality in a field (particularly MRI) which is evolving continuously.-- *European Journal of Nuclear Medicine* Highly recommended for advanced undergraduate and graduate students of anatomy and for all medical libraries.-- *Choice* The large, lucid pictures have labels that are extremely well done. The authors have skillfully used sufficient labels to identify all important structures yet few enough to avoid confusion and clutter.-- *Mayo Clinic Proceedings* Overall, this is an excellent atlas, a useful resource for the general radiologist and resident in training.-- *Radiology*

ct cross sectional anatomy: Sectional Anatomy for Imaging Professionals - E-Book Lorrie L. Kelley, Connie Petersen, 2012-04-25 An ideal resource for the classroom or the clinical setting, *Sectional Anatomy for Imaging Professionals, 3rd Edition* provides a comprehensive, easy-to-understand approach to the sectional anatomy of the entire body. Side-by-side presentations of actual diagnostic images from both MRI and CT modalities and corresponding anatomic line drawings illustrate the planes of anatomy most commonly demonstrated by diagnostic imaging. Concise descriptions detail the location and function of the anatomy, and clearly labeled images help you confidently identify anatomic structures during clinical examinations and produce the best possible diagnostic images. - Side-by-side presentation of anatomy illustrations and corresponding CT and MRI images clarifies the location and structure of sectional anatomy. - More than 1,500 high-quality images detail sectional anatomy for every body plane commonly imaged in the clinical setting. - Pathology boxes help you connect commonly encountered pathologies to related anatomy for greater diagnostic accuracy. - Anatomy summary tables provide quick access to muscle information, points of origin and insertion, and muscle function for each muscle group. - Reference drawings and corresponding scanning planes accompany actual images to help you recognize the correlation between the two. - NEW! 150 new scans and 30 new line drawings familiarize you with the latest 3D and vascular imaging technology. - NEW! Chapter objectives help you concentrate on the most important chapter content and study more efficiently. - NEW! Full labels on all scans provide greater diagnostic detail at a glance.

ct cross sectional anatomy: Human Sectional Anatomy Adrian Kendal Dixon, David J. Bowden, Bari M. Logan, Harold Ellis, 2017-10-17 First published in 1991, *Human Sectional Anatomy* set new standards for the quality of cadaver sections and accompanying radiological images. Now in its fourth edition, this unsurpassed quality remains and is further enhanced by the addition of new material. The superb full-colour cadaver sections are compared with CT and MRI images, with accompanying, labelled, line diagrams. Many of the radiological images have been replaced with new examples for this latest edition, captured using the most up-to date imaging technologies to ensure excellent visualization of the anatomy. The photographic material is enhanced by useful notes with details of important anatomical and radiological features. Beautifully presented in a convenient and portable format, the fourth edition of this popular pocket atlas continues to be an essential textbook for medical and allied health students and those taking postgraduate qualifications in radiology, surgery and medicine, and an invaluable ready-reference for all practising anatomists,

radiologists, radiographers, surgeons and medics.

ct cross sectional anatomy: CT and MRI in Congenital Heart Diseases Ramiah Rajeshkannan, Vimal Raj, Sanjaya Viswamitra, 2020-12-18 This book covers the cross-sectional imaging of congenital heart diseases, and features a wealth of relevant CT and MRI images. Important details concerning anatomy, physiology, embryology and management options are discussed, and the key technical aspects of performing the imaging are explained step by step. Written by a team of respected authors, the book is richly illustrated and supplemented with access to a number of clinical videos. Intended to provide quick and reliable access to high-quality MRI and CT images of frequently encountered congenital and structural heart abnormalities, the book offers a go-to guide for imaging physicians, helping them overcome the steep learning curve for pediatric cardiac imaging.

ct cross sectional anatomy: Sectional Anatomy E. Edmund Kim, Martha V. Mar, Tomio Inoue, June-Key Chung, 2008-10-30 This timely atlas details advancements in PET/CT and SPECT/CT. Each chapter provides nuclear medicine practitioners, radiologists, oncologists, and residents with detailed information on normal anatomy of FDG PET/CT, variations and artifacts of FDG PET/CT, normal anatomy of non-FDG PET/CT, and normal anatomy of PET/CT and SPECT/CT. Coverage emphasizes anatomy to reinforce the names of organs and to support familiarization with normal and abnormal findings. The atlas has been compiled with help from experienced contributors from several top international imaging centers. Throughout the text, four-color images aid readers in proper interpretation.

ct cross sectional anatomy: Liver Imaging Ersan Altun, Mohamed El-Azzazi, Richard C. Semelka, 2015-05-26 The first single source work to deal with the two primary radiologic modalities in diagnosing and treating benign and malignant diseases of the liver, presented with clearly laid out MRI and CT correlations. Developed by an editor team led by one of the world's leading authorities in abdominal imaging, Richard C. Semelka MD. User-friendly, atlas-style presentation, with over 1500 MRI and CT images in over 320 figures featuring state-of-the-art MR and CT imaging sequences, multidetector row CT images, 3D reformatted images, breath-hold MRI sequences, and cutting-edge MR 3T images Highly practical approach for imaging of focal and diffuse liver lesions, complete relevant and systematic (differential) diagnostic information, the latest references to primary literature and clinical evidence, and patient management possibilities Reflects a pattern-recognition approach to MRI and CT imaging, assisting with efficient scanning of images and assessment and diagnosis of disorders

ct cross sectional anatomy: Step by Step® Cross-sectional Anatomy Karthikeyan D,

ct cross sectional anatomy: Atlas of Sectional Radiological Anatomy for PET/CT Mehmet T. Kitapci, 2012-06-09 The horizons of sophisticated imaging have expanded with the use of combined positron emission tomography (PET) and computed tomography (CT). PET-CT has revolutionized medical imaging by adding anatomic localization to functional imaging, thus providing physicians with information that is vital for the accurate diagnosis and treatment of pathologies. Since the integration of PET and CT several years ago, PET/CT procedures are now routine at leading medical centers throughout the world. This has increased the importance of nuclear medicine physicians acquiring a broad knowledge in sectional anatomy for image interpretation. The Atlas of Sectional Radiological Anatomy for PET/CT is a user-friendly guide presenting high-resolution, full-color images of anatomical detail and focuses solely on normal FDG distribution throughout the head & neck, thorax, abdomen, and pelvis, the primary sites for cancer detection and treatment through PET/CT.

ct cross sectional anatomy: CT Anatomy for Radiotherapy Peter Bridge, David J Tipper, 2017-03-21

ct cross sectional anatomy: Introduction to Sectional Anatomy Michael E. Madden, 2008 Featuring all the latest imaging modalities—including ultrasound, MR, and PET/CT—this Second Edition text provides a solid understanding of sectional anatomy and its applications in clinical imaging. Chapters on each body region include patient CT and MR images shown in sequence

through multiple planes, followed by clinical cases centered on CT, MR, ultrasound, and PET/CT images. By comparing images from different patients, readers learn to distinguish normal anatomic variations from variations that indicate disease or injury. This edition includes new clinical cases and has a new layout that makes it easier to compare images from several patients. Each chapter ends with clinical application questions.

ct cross sectional anatomy: *Atlas of Clinical Imaging and Anatomy of the Equine Head* Larry Kimberlin, Alex zur Linden, Lynn Ruoff, 2016-11-30 Atlas of Clinical Imaging and Anatomy of the Equine Head presents a clear and complete view of the complex anatomy of the equine head using cross-sectional imaging. Provides a comprehensive comparative atlas to structures of the equine head Pairs gross anatomy with radiographs, CT, and MRI images Presents an image-based reference for understanding anatomy and pathology Covers radiography, computed tomography, and magnetic resonance imaging

ct cross sectional anatomy: *An Atlas of Forearm and Hand Cross-sectional Anatomy* Roy A. Meals, Leanne L. Seeger, 1991

ct cross sectional anatomy: *Feline Diagnostic Imaging* Merrilee Holland, Judith Hudson, 2020-04-21 Vorrangig werden radiologische und Ultraschallverfahren vorgestellt. Komplexere Bildgebungsverfahren wie Computertomographie und MRT werden ebenfalls präsentiert. Das Referenzwerk enthält mehr als 1.750 hochwertige Abbildungen und ist eine wahre Fundgrube für Veterinärmediziner, die sich insbesondere auf die Behandlung von Katzen spezialisiert haben. Feline Diagnostic Imaging beschäftigt sich zunächst mit der Auswertung von unauffälligen und pathologischen Röntgenaufnahmen des Thorax, Abdomens und des Bewegungsapparats. Im Anschluss werden Diagnosen aus gängigen echokardiographischen und Ultraschalluntersuchungen erläutert. Auch beschreibt das Referenzwerk bildgebende Untersuchungen des Schädels mittels Computertomographie sowie Gehirn- und Wirbelsäulenerkrankungen, die über ein MRT erkannt werden können. - Präsentiert bildgebende Techniken und konzentriert sich dabei auf die Anforderungen bei der Untersuchung von Katzen. - Legt den Schwerpunkt auf gängige Verfahren, behandelt aber auch komplexere Bildgebungstechniken. - Gibt einen vollständigen Überblick über diagnostischen Imaging-Verfahren bei Katzen. - Mit einer Fülle von Tipps und Tricks für die Behandlung von Katzen. - Ein Muss für Veterinärmediziner, die sich auf Katzen spezialisiert haben. Feline Diagnostic Imaging legt in einzigartiger Weise den Fokus auf Katzen und ist daher ein Muss für Veterinärmediziner, die ihre Kompetenzen bei diagnostischen Bildgebungsverfahren verbessern möchten. Das Buch eignet sich ebenfalls hervorragend für Fachtierärzte für Radiologie, Studenten der Veterinärmedizin und Kliniker.

ct cross sectional anatomy: *Cross-Sectional Imaging of the Abdomen and Pelvis* Khaled M. Elsayes, 2015-03-26 This book offers concise descriptions of cross-sectional imaging studies of the abdomen and pelvis, supplemented with over 1100 high-quality images and discussion of state-of-the-art techniques. It is based on the most common clinical cases encountered in daily practice and uses an algorithmic approach to help radiologists arrive first at a working differential diagnosis and then reach an accurate diagnosis based on imaging features, which incorporate clinical, laboratory, and other underlying contexts. The book is organized by anatomical organ of origin and each chapter provides a brief anatomical background of the organ under review; explores various cross-sectional imaging techniques and common pathologies; and presents practical algorithms based on frequently encountered imaging features. Special emphasis is placed on the role of computed tomography (CT) and magnetic resonance imaging (MRI). In addition to algorithmic coverage of many pathological entities in various abdominopelvic organs, unique topics are also examined, such as imaging of organ transplant (including kidney, liver and pancreas), evaluation of perianal fistula, and assessment of rectal carcinoma and prostate carcinoma by MRI. Cross-Sectional Imaging of the Abdomen and Pelvis: A Practical Algorithmic Approach is a unique and practical resource for radiologists, fellows, and residents.

ct cross sectional anatomy: *MRI and CT of the Female Pelvis* Bernd Hamm, Rosemarie Forstner, 2007-01-19 This volume provides a comprehensive account of the use of MRI and CT

cross-sectional imaging techniques to identify and characterize developmental anomalies and acquired diseases of the female genital tract. Benign and malignant diseases are considered, and attention is also paid to normal anatomical findings and variants. Emphasis is on the most recent diagnostic and technical advances, and the text is complemented by detailed illustrations.

ct cross sectional anatomy: Practical Atlas of Computed Tomography Hariqbal M. D. Singh, Hariqbal Singh, Sushil Kachewar, 2010-11-26 A systematic approach to Computed Tomographic imaging, this book contains normal anatomy, diverse pathologies and cross sectional anatomy to allow the specialist radiologist in practice or training to interpret and diagnose. The book is organised by body system and includes normal anatomy and a wide range of pathologies. Each clearly labelled image is accompanied by a reference image plane to allow ease of interpretation. Self assessment tools are also included.

ct cross sectional anatomy: Atlas of Cross-sectional Anatomy and Radiological Imaging David J. Jackowe, 2012 The study of both cadaveric axial cross-sections and CT scans is the basis of 21st century anatomy, and the cornerstone of clinical diagnostics. Modern medical imaging, such as CT (Computed Tomography) scans, produce 1-Dimensional anatomic cross-sections of the axial plane. Learning the proper sequence and orientation of axial cross-sections and CT scans is often extremely challenging, even for the most dedicated students of anatomy: The shapes seen in the axial plane have little relation to the more familiar coronal plane. Most texts abandon students to simply memorize the shapes seen at high-yield vertebral levels or perform tricky mental gymnastics, as they must mentally rotate the axial plane to the more familiar coronal. Students are further frustrated when learning CT scans, as the shapes seen in gray/white CT slices have little relation to the anatomic structures from which they are derived. This text serves to solve these problems by illustrating the sequence of axial cross-sections and CT scans in unique 3- Dimensional illustrations. This 3-D approach clearly demonstrates the relation of the shapes seen in cross- sections and CTs to their more familiar coronal/sagittal orientation. The illustrations themselves have been done by Dr Jackowe in the classic style of Vesalius and Bourguery, thus creating a work that is both informative and artistic, the first aesthetic anatomy textbook for many years. The atlas will serve as a review book, suitable for self-study and as a companion to standard anatomy textbooks. It will appeal to medical/anatomy students, medical residents, and radiologists, as well as the general science reader who will appreciate the quality of the illustrations.

ct cross sectional anatomy: Anatomy to Color and Study Ray Poritsky, Raphael Poritsky, 2003 With complete coverage of all body systems, this highly popular atlas-type coloring book teaches anatomy using hundreds of detailed, high-quality drawings. Dr. Poritsky uses current nomenclature and sprinkles the book with etymologic cartoons. The new edition is vastly updated with over 200 new drawings, bringing the total to 460. Simple and clear coverage of gross anatomy of the human body Uses current nomenclature for anatomic terminology Extensive labeling of structures and brief descriptive text Seven body regions are depicted with 460 anatomical drawings The reader identifies, labels, and colors each section, thereby learning or reinforcing anatomic knowledge and aiding the memory The anatomist-artist author has a flair for creating clear and interesting anatomical depictions Witty cartoons describe word origins in humorous and memorable fashion (anatomic terms are often cumbersome and somewhat complex, making them difficult to remember) 250 new anatomical plates More extensive coverage of cardiothoracic structures Enhanced coverage of upper and lower extremities

ct cross sectional anatomy: Cross-Sectional Anatomy for Computed Tomography Michael L. Farkas, 2011-11-12 The clinical acceptance of computed anatomic cross-sections. Schematic line tomography (CT) as an integral part of our drawings are also generously used to illustrate particularly complex anatomic regions and help the reader obtain a correct with near anatomic precision. However, perspective on these more difficult regions. the radiologist must first be knowledgeable The book successfully presents a clear per of the complexities of normal anatomy be spective on the anatomy we see daily in fore he can truly make full use of this tech using cross-sectional imaging

techniques. nology. This book will prove useful as a learning Michael Farkas has truly made our task guide for the uninitiated, and as a refer as radiologists easier. As noted in the ence for the more experienced. Either preface, the book carefully correlates rep way, it is an important contribution to our resentative CT slices with corresponding literature. Elliot K. Fishman, M.D.

ct cross sectional anatomy: *CT Teaching Manual* Matthias Hofer, 2021-05-18 Ideal for residents starting in radiology and radiologic technologists, this concise manual is the perfect introduction to the physics and practice of CT and the interpretation of basic CT images. Designed as a systematic learning tool, it introduces the use of CT scanners for all organs, and includes positioning, use of contrast media, representative CT scans of normal and pathological findings, explanatory drawings with keyed anatomic structures, and an overview of the most important measurement data. Finally, self-assessment quizzes - including answers - at the end of each chapter help the reader monitor progress and evaluate knowledge gained. New in this fifth edition: Recent technical developments such as dual source CT, protocols for CT angiography, and PET/CT fusion. This book includes complimentary access to an online version on <https://medone.thieme.com>.

ct cross sectional anatomy: *Diagnostic and Surgical Imaging Anatomy* Michael P. Federle, 2006 Bringing readers close up to see key structures with meticulously labeled anatomic landmarks from axial, coronal, and sagittal planes, this volume combines a rich pictorial database of high-resolution images and lavish, 3-D color illustrations to help practitioners interpret multiplanar scans with confidence.

ct cross sectional anatomy: *Atlas of Small Animal CT and MRI* Erik Wisner, Allison Zwingenberger, 2015-03-06 Der Atlas of Small Animal CT & MRI ist ein Nachschlagewerk für die klinische Praxis mit unzähligen Aufnahmen und Abbildungen zur Diagnose häufiger Erkrankungen bei Hunden und Katzen. - Enthält über 3000 hochwertige CT- und MRT-Aufnahmen sowie zugehörige Bilder zur Diagnostik. - Verfolgt einen einzigartigen Ansatz durch die Gegenüberstellung von Aufnahmen aus bildgebenden Verfahren und pathologischen Befunden. - Legt den Schwerpunkt auf wichtige Aspekte der jeweiligen Aufnahmen, die für die Diagnose von Erkrankungen bei Hund und Katze relevant sind. - Autoren sind internationale Fachexperten auf den Gebiet.

ct cross sectional anatomy: *Anatomy for Diagnostic Imaging E-Book* Stephanie Ryan, Michelle McNicholas, Stephen J. Eustace, 2011-12-02 This book covers the normal anatomy of the human body as seen in the entire gamut of medical imaging. It does so by an initial traditional anatomical description of each organ or system followed by the radiological anatomy of that part of the body using all the relevant imaging modalities. The third edition addresses the anatomy of new imaging techniques including three-dimensional CT, cardiac CT, and CT and MR angiography as well as the anatomy of therapeutic interventional radiological techniques guided by fluoroscopy, ultrasound, CT and MR. The text has been completely revised and over 140 new images, including some in colour, have been added. A series of 'imaging pearls' have been included with most sections to emphasise clinically and radiologically important points. The book is primarily aimed at those training in radiology and preparing for the FRCR examinations, but will be of use to all radiologists and radiographers both in training and in practice, and to medical students, physicians and surgeons and all who use imaging as a vital part of patient care. The third edition brings the basics of radiological anatomy to a new generation of radiologists in an ever-changing world of imaging. This book covers the normal anatomy of the human body as seen in the entire gamut of medical imaging. It does so by an initial traditional anatomical description of each organ or system followed by the radiological anatomy of that part of the body using all the relevant imaging modalities. The third edition addresses the anatomy of new imaging techniques including three-dimensional CT, cardiac CT, and CT and MR angiography as well as the anatomy of therapeutic interventional radiological techniques guided by fluoroscopy, ultrasound, CT and MR. The text has been completely revised and over 140 new images, including some in colour, have been added. A series of 'imaging pearls' have been included with most sections to emphasise clinically and radiologically important points. The book is primarily aimed at those training in radiology, but will be of use to all radiologists and radiographers both in training and in practice, and to medical students, physicians and surgeons and all who use

imaging as a vital part of patient care. The third edition brings the basics of radiological anatomy to a new generation of radiologists in an ever-changing world of imaging. - Anatomy of new radiological techniques and anatomy relevant to new staging or treatment regimens is emphasised. - 'Imaging Pearls' that emphasise clinically and radiologically important points have been added throughout. - The text has been revised to reflect advances in imaging since previous edition. - Over 100 additional images have been added.

ct cross sectional anatomy: Pocket Atlas of Sectional Anatomy, Volume I: Head and Neck Torsten Bert Moeller, Emil Reif, 2013-12-11 This comprehensive, easy-to-consult pocket atlas is renowned for its superb illustrations and ability to depict sectional anatomy in every plane. Together with its two companion volumes, it provides a highly specialized navigational tool for all clinicians who need to master radiologic anatomy and accurately interpret CT and MR images. Special features of Pocket Atlas of Sectional Anatomy: Didactic organization in two-page units, with high-quality radiographs on one side and brilliant, full-color diagrams on the other Hundreds of high-resolution CT and MR images made with the latest generation of scanners (e.g., 3T MRI, 64-slice CT) Consistent color coding, making it easy to identify similar structures across several slices Concise, easy-to-read labeling of all figures Updates for the 4th edition of Volume I: New cranial CT imaging sequences of the axial and coronal temporal bone Expanded MR section, with all new 3T MR images of the temporal lobe and hippocampus, basilar artery, cranial nerves, cavernous sinus, and more New arterial MR angiography sequences of the neck and additional larynx images Compact, easy-to-use, highly visual, and designed for quick recall, this book is ideal for use in both the clinical and study settings.

ct cross sectional anatomy: *Atlas of Comparative Sectional Anatomy of 6 invertebrates and 5 vertebrates* Géza Zboray, Zsolt Kovács, György Kriska, Kinga Molnár, Zsolt Pálfi, 2011-02-04 This atlas contains 189 coloured images taken from transversal, horizontal and sagittal sections of eleven organisms widely used in university teaching. Six invertebrate and five vertebrate species – from the nematode worm (*Ascaris suum*) to mammals (*Rattus norvegicus*) – are shown in detailed images. Studying the macrosections with unaided eyes, with a simple magnifier or binocular microscope might be of great help to accomplish traditional anatomical studies and to establish a certain spatial experience/space perception. This volume will be of great interest for biology students, researchers and teachers of comparative anatomy. It might act as supporting material of practical courses. Furthermore, medical practitioners, agricultural specialists and researchers having an interest in comparative anatomy might also benefit from it.

ct cross sectional anatomy: Pocket Atlas of Sectional Anatomy Torsten B. Moeller, Torsten B. Möller, Emil Reif, 2000 This the first volume of a two-volume set that describes the anatomical details visualized in diagnostic tomography. As a comprehensive reference, it is an aid when interpreting images; anatomic structures presented in representative cross-sectional CT and MRI images; schematic drawings of the highest didactic quality are clearly juxtaposed with the CT and MRI images; anatomic structures or functional units are color-coded in the drawings to facilitate identification. In this updated second edition, photos have been replaced with better quality substitutes, coronal images for MRI have been added, and cerebral vasculature is now included.

ct cross sectional anatomy: Workbook for Sectional Anatomy for Imaging Professionals Lorrie L. Kelley, Connie Petersen, 2012-01-01 This workbook uses an integrated approach to learning sectional anatomy and applying it to diagnostic imaging. It facilitates comprehension, learning, and retention of the material presented in Kelley's Sectional Anatomy for Imaging Professionals, 3rd Edition. In addition to fill-in-the-blank, matching, multiple-choice, true/false, puzzles, fill-in-the-table, and short-answer questions, this new edition includes 300 illustrations from the main text for labeling practice. Three post tests cover neurologic, body, and extremity content, offering additional opportunities for readers to test their comprehension. Chapter objectives focus your attention on the important concepts you are expected to master by the end of the chapter. A variety of engaging exercises, such as matching, true/false, fill-in-the-blank, fill-in-the-table, and labeling aid your learning and retention. Memory learning aids, such as mnemonics, help you

memorize quickly so you can concentrate more on applications of concepts. Updated material corresponds with updates to the main text. More cross-reference images and anatomy maps have been added for additional guidance in labeling exercises. Additional exercises reinforce the relationship of specific structures to surrounding anatomy.

ct cross sectional anatomy: CT of the Heart U. Joseph Schoepf, 2019-04-01 This book is a comprehensive and richly-illustrated guide to cardiac CT, its current state, applications, and future directions. While the first edition of this text focused on what was then a novel instrument looking for application, this edition comes at a time where a wealth of guideline-driven, robust, and beneficial clinical applications have evolved that are enabled by an enormous and ever growing field of technology. Accordingly, the focus of the text has shifted from a technology-centric to a more patient-centric appraisal. While the specifications and capabilities of the CT system itself remain front and center as the basis for diagnostic success, much of the benefit derived from cardiac CT today comes from avant-garde technologies enabling enhanced visualization, quantitative imaging, and functional assessment, along with exciting deep learning, and artificial intelligence applications. Cardiac CT is no longer a mere tool for non-invasive coronary artery stenosis detection in the chest pain diagnostic algorithms; cardiac CT has proven its value for uses as diverse as personalized cardiovascular risk stratification, prediction, and management, diagnosing lesion-specific ischemia, guiding minimally invasive structural heart disease therapy, and planning cardiovascular surgery, among many others. This second edition is an authoritative guide and reference for both novices and experts in the medical imaging sciences who have an interest in cardiac CT.

ct cross sectional anatomy: Cross-sectional Anatomy for Computed Tomography Michael Farkas, Stefan Kubik, 1988-01-01

ct cross sectional anatomy: CT Atlas of Adult Congenital Heart Disease Wojciech Mazur, Marilyn J. Siegel, Tomasz Miszalski-Jamka, Robert Pelberg, 2013-07-01 The aims and scope of this atlas include a complete review of the embryology of the normal heart, the normal cardiac anatomy along with a complete discussion of the terms and definitions used to identify and clarify both normal and abnormal anatomy. In addition, techniques of cardiac CT angiography as it pertains to imaging congenital abnormalities are discussed including radiation concepts and radiation saving techniques. The bulk of this book then goes on to completely review the field of adult congenital heart disease using text and more importantly a multitude of pictorial examples (in color and grey scale) to demonstrate the abnormalities. Drawings accompany each picture to better explain the example. Furthermore, difficult and complex anatomical examples are supplemented with digital images and movies to aid in illustrating and understanding the anatomy. Each general set of anomalies as well as each specific abnormality or set of abnormalities includes a concise and simple review of the embryology and epidemiology of the abnormality as well as a concise explanation of the anatomy of the abnormality. In addition, the methods to identify and recognize the abnormality by computed tomography is discussed. Finally, the prognosis and common treatment options for the anomaly are addressed within this comprehensive book.

ct cross sectional anatomy: Comparative Interpretation of CT and Standard Radiography of the Chest Emmanuel E. Coche, Benoit Ghaye, Johan de Mey, Philippe Duyck, 2011-01-18 Standard radiography of the chest remains one of the most widely used imaging modalities but it can be difficult to interpret. The possibility of producing cross-sectional, reformatted 2D and 3D images with CT makes this technique an ideal tool for reinterpreting standard radiography of the chest. The aim of this book is to provide a comprehensive overview of chest radiography interpretation by means of a side-by-side comparison between chest radiographs and CT images. Introductory chapters address the indications for and difficulties of chest radiography as well as the technical and practical aspects of CT reconstruction and image comparison. Thereafter, the radiographic and CT presentations of both anatomical variants and a wide range of diseases and disorders are illustrated and discussed by renowned experts in thoracic imaging. The book is complemented by online extra material which provides many further educational examples.

ct cross sectional anatomy: Atlas and Anatomy of PET/MRI, PET/CT and SPECT/CT E. Edmund Kim, Vanessa Murad, Jin-Chul Paeng, Gi-Jeong Cheon, 2022-02-04 This atlas showcases cross-sectional anatomy for the proper interpretation of images generated from PET/MRI, PET/CT, and SPECT/CT applications. Hybrid imaging is at the forefront of nuclear and molecular imaging and enhances data acquisition for the purposes of diagnosis and treatment. Simultaneous evaluation of anatomic and metabolic information about normal and abnormal processes addresses complex clinical questions and raises the level of confidence of the scan interpretation. Extensively illustrated with high-resolution PET/MRI, PET/CT and SPECT/CT images, this atlas provides precise morphologic information for the whole body as well as for specific regions such as the head and neck, abdomen, and musculoskeletal system. Atlas and Anatomy of PET/MRI, PET/CT, AND SPECT/CT, Second Edition is a unique resource for physicians and residents in nuclear medicine, radiology, oncology, neurology, and cardiology.

ct cross sectional anatomy: Atlas of Human Anatomy on CT Imaging Hariqbal Singh, Anubhar Khandelwal, Sushil Kachewar, 2010-01-31

ct cross sectional anatomy: CT Urography Stuart G. Silverman, Richard H. Cohan, 2007 Featuring over 500 images, this atlas is the first text on performing and interpreting CT urography. Chapters detail the indications and techniques for CT urography, review the risks of radiation exposure, show how normal urinary tract anatomy and variants appear on CT scans, and demonstrate a wide range of urinary tract abnormalities as they appear on thin-section CT. The final chapter illustrates artifacts and diagnostic pitfalls. Chapters on abnormalities follow a case-based teaching file format. Each case is presented on a two-page spread, with images and succinct discussion of the entity and how CT urography was used to diagnose it.

ct cross sectional anatomy: Computed Tomography for Technologists Lois E. Romans, 2010-02-01 Leveraging the organization and focus on exam preparation found in the comprehensive text, this Exam Review will help any student to successfully complete the ARRT General Radiography and Computed Tomography exams. The book includes a bulleted format review of content, Registry-style questions with answers and rationales, and a mock exam following the ARRT format. The companion website offers an online testing simulation engine.

github - Git - remote: Repository not found - Stack Overflow

Jun 6, 2017 · This message can occur when a repository IS found, but we don't have commit access. Not well-worded! I received the repo-not-found message after cloning a gitHub repository created for me by my boss. I could clone and commit locally, but could not push commits upstream. The repository owner had not given me write access. Solved by a plea for write ...

sql - Convert Datetime column from UTC to local time in select ...

Nov 7, 2011 · I'm doing a few SQL select queries and would like to convert my UTC datetime column into local time to be displayed as local time in my query results. Note, I am NOT looking to do this conversion via

sql server - CDC is enabled, but cdc.dbo_CT table is ...

May 19, 2014 · However, even though the table_name table is being populated, I never see anything in the CT table. I have other tables that have CDC enabled for them in the same database which are being updated, and CDC is capturing data for them and storing it in the CT table created for that specific table.

Why we require temporal table in SQL Server 2016 as we have ...

Aug 26, 2016 · What advantages do Temporal Tables have over Change Data Capture or Change Tracking in SQL Server?

c++ - .c vs .cc vs. .cpp vs .hpp vs .h vs .cxx - Stack Overflow

Possible Duplicates: *.h or *.hpp for your class definitions What is the difference between .cc and .cpp file suffix? I used to think that it used to be that: .h files are header files for C and C...

c# - Default parameter for CancellationToken - Stack Overflow

3. Making the parameter nullable and using null as default value: Task DoAsync(..., CancellationToken? ct = null) { ... ct ?? CancellationToken.None ... } I like this solution least because nullable types come with a small runtime overhead, and references to the cancellation token become more verbose because of the null coalescing operator ??.

r - Difference between as.POSIXct/as.POSIXlt and strptime for ...

Well, the functions do different things. First, there are two internal implementations of date/time: POSIXct, which stores seconds since UNIX epoch (+some other data), and POSIXlt, which stores a list of day, month, year, hour, minute, second, etc. strptime is a function to directly convert character vectors (of a variety of formats) to POSIXlt format. as.POSIXlt converts a variety of ...

t sql - Combining INSERT INTO and WITH/CTE - Stack Overflow

I have a very complex CTE and I would like to insert the result into a physical table. Is the following valid? INSERT INTO dbo.prf_BatchItemAdditionalAPartyNos (BatchID, AccountNo,

What do "ct" and "lt" (in POSIXct and POSIXlt) mean?

Jun 27, 2017 · I am interested, what "ct" and "lt" (in POSIXct and POSIXlt) mean. Are they some kind of abbreviations? E.g., does "ct" mean "calendar time" and "lt" something else?

Determine and set timezone in POSIXct, POSIXlt, strptime, etc. in R

Jun 8, 2016 · Now, if you want to change time zones after the original assignment: attr(t.ct, "tzone") <- "UTC" #this will SHIFT the time zone to UTC attr(t.lt, "tzone") <- "UTC" #this will REPLACE the time zone to UTC t.ct t.lt As for your problem with strptime and %z, this does not give you the time zone attribute.

github - Git - remote: Repository not found - Stack Overflow

Jun 6, 2017 · This message can occur when a repository IS found, but we don't have commit access. Not well-worded! I received the repo-not-found message after cloning a gitHub ...

sql - Convert Datetime column from UTC to local time in select ...

Nov 7, 2011 · I'm doing a few SQL select queries and would like to convert my UTC datetime column into local time to be displayed as local time in my query results. Note, I am NOT ...

sql server - CDC is enabled, but cdc.dbo_CT table is ...

May 19, 2014 · However, even though the table_name table is being populated, I never see anything in the CT table. I have other tables that have CDC enabled for them in the same ...

Why we require temporal table in SQL Server 2016 as we have ...

Aug 26, 2016 · What advantages do Temporal Tables have over Change Data Capture or Change Tracking in SQL Server?

c++ - .c vs .cc vs .cpp vs .hpp vs .h vs .cxx - Stack Overflow

Possible Duplicates: *.h or *.hpp for your class definitions What is the difference between .cc and .cpp file suffix? I used to think that it used to be that: .h files are header files for C and C...

c# - Default parameter for CancellationToken - Stack Overflow

3. Making the parameter nullable and using null as default value: Task DoAsync(...,

CancellationToken? ct = null) { ... ct ?? CancellationToken.None ... } I like this solution least ...

r - Difference between as.POSIXct/as.POSIXlt and strptime for ...

Well, the functions do different things. First, there are two internal implementations of date/time: POSIXct, which stores seconds since UNIX epoch (+some other data), and POSIXlt, which ...

t sql - Combining INSERT INTO and WITH/CTE - Stack Overflow

I have a very complex CTE and I would like to insert the result into a physical table. Is the following valid? INSERT INTO dbo.prf_BatchItemAdditionalAPartyNos (BatchID, AccountNo,

What do "ct" and "lt" (in POSIXct and POSIXlt) mean?

Jun 27, 2017 · I am interested, what "ct" and "lt" (in POSIXct and POSIXlt) mean. Are they some kind of abbreviations? E.g., does "ct" mean "calendar time" and "lt" something else?

Determine and set timezone in POSIXct, POSIXlt, strptime, etc. in R

Jun 8, 2016 · Now, if you want to change time zones after the original assignment: attr(t.ct, "tzone") <- "UTC" #this will SHIFT the time zone to UTC attr(t.lt, "tzone") <- "UTC" #this will ...

[Back to Home](#)