Dorsal Hand Surface Anatomy



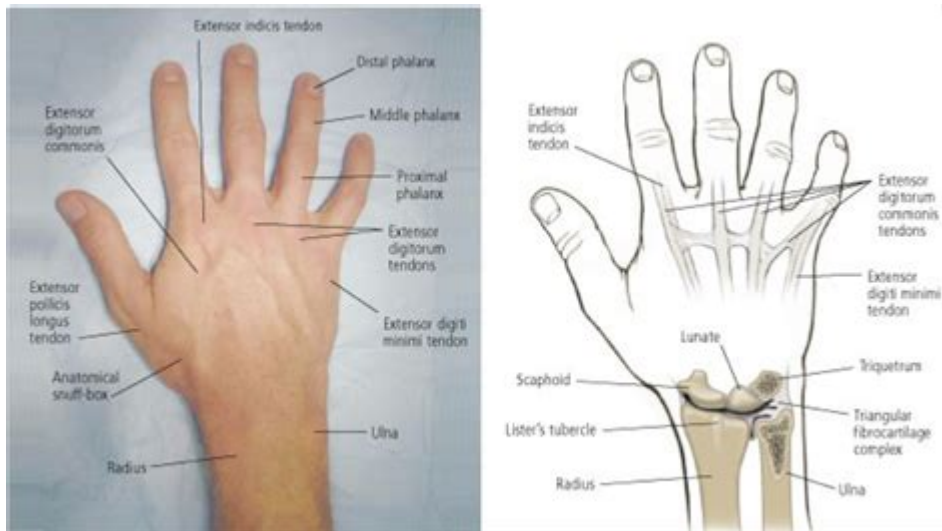

Dorsal Hand Surface Anatomy: A Comprehensive Guide

Understanding the intricate anatomy of the dorsal hand surface is crucial for healthcare professionals, artists, and anyone interested in the human body's complex design. This comprehensive guide delves into the detailed anatomy of the dorsal hand, exploring its bones, muscles, tendons, nerves, and vasculature. We'll break down the complex structures into easily digestible sections, ensuring a thorough understanding for readers of all levels. Prepare to uncover the fascinating world of dorsal hand surface anatomy!

H2: Bony Framework of the Dorsal Hand

The foundation of the dorsal hand is its skeletal structure. This primarily comprises the carpal bones (eight small bones arranged in two rows), the metacarpals (five long bones forming the palm), and the phalanges (14 bones making up the fingers).

H3: Carpal Bones: The proximal row consists of the scaphoid, lunate, triquetrum, and pisiform. The distal row includes the trapezium, trapezoid, capitate, and hamate. Their precise arrangement and articulation allow for the hand's remarkable

dexterity.

H3: Metacarpals & Phalanges: The metacarpals articulate with the carpal bones proximally and with the phalanges distally. Each finger (excluding the thumb) consists of three phalanges: proximal, middle, and distal. The thumb possesses only two phalanges: proximal and distal. Understanding the articulation points between these bones is key to comprehending hand movement.

H2: Muscles and Tendons of the Dorsal Hand

The dorsal hand surface showcases a complex interplay of muscles and tendons responsible for finger extension, wrist extension, and abduction.

H3: Extensor Tendons: Numerous extensor tendons traverse the dorsal hand, originating primarily from the forearm muscles. These include the extensor digitorum, extensor indicis, extensor digiti minimi, extensor carpi radialis longus, extensor carpi radialis brevis, and extensor carpi ulnaris. These tendons are crucial for finger and wrist extension, allowing actions like straightening the fingers and extending the wrist backward. Their arrangement and interaction create the characteristic ridges and depressions visible on the dorsal hand surface.

H3: Intrinsic Hand Muscles: While the majority of the dorsal hand's powerful extensor muscles are extrinsic (originating in

the forearm), several intrinsic muscles contribute to fine motor control and hand positioning. These are generally smaller muscles located within the hand itself. Their detailed anatomy is often explored further in advanced anatomical studies.

H2: Neurovascular Supply of the Dorsal Hand

The dorsal hand receives its sensory and motor innervation from various nerves and its blood supply from a network of arteries and veins.

H3: Dorsal Sensory Nerves: The dorsal cutaneous branches of the radial nerve primarily provide sensory innervation to the dorsal hand. This nerve is crucial for feeling sensations like touch, temperature, and pain on the back of the hand. Its specific branches innervate different regions of the hand, creating overlapping sensory zones.

H3: Dorsal Arterial Supply: The dorsal hand's arterial supply originates from the dorsal carpal arch, which is formed by branches of the radial and ulnar arteries. This arch ensures a robust blood supply to the hand, sustaining its complex functions. The veins mirror the arterial arrangement, facilitating efficient blood drainage.

H2: Clinical Relevance of Dorsal Hand Anatomy

A thorough understanding of dorsal hand anatomy is vital in various clinical settings.

H3: Fracture Diagnosis and Treatment: Radiographic interpretation and surgical intervention for fractures of the carpal bones, metacarpals, and phalanges require detailed knowledge of the dorsal hand's bony anatomy.

H3: Tendon Injuries: Many athletic and occupational injuries involve the extensor tendons, requiring precise diagnosis and rehabilitation strategies based on a comprehensive understanding of their anatomy and biomechanics.

H3: Nerve Compression Syndromes: Conditions like carpal tunnel syndrome, although primarily affecting the palmar side, can have implications for the dorsal hand, requiring a holistic understanding of the neurovascular structures.

Conclusion

The dorsal hand surface, although often overlooked, boasts a complex and fascinating anatomy. From its intricate skeletal structure to its sophisticated network of muscles, tendons, nerves, and blood vessels, the dorsal hand plays a crucial role in our daily lives. This detailed exploration provides a strong foundation for understanding this remarkable region of the human body, benefiting healthcare professionals, artists, and anyone fascinated by the human form's intricacies.

FAQs

1. What is the difference between the dorsal and palmar surfaces of the hand? The dorsal surface refers to the back of the hand, while the palmar surface is the palm. They differ significantly in their bony structure, musculature, and neurovascular supply.
2. Which nerve is primarily responsible for sensation on the dorsal hand? The dorsal cutaneous

branch of the radial nerve is the primary sensory nerve for the dorsal hand.

3. What are the common injuries affecting the dorsal hand? Common injuries include fractures of the carpal bones and metacarpals, tendon injuries (especially extensor tendon injuries), and sprains.

4. How does understanding dorsal hand anatomy aid in surgical procedures? Accurate knowledge of bony landmarks, tendon pathways, and neurovascular structures is crucial for successful surgical interventions such as fracture repair, tendon reconstruction, and nerve decompression.

5. Are there any anatomical variations in the dorsal hand? Like all anatomical structures, minor variations can exist in the dorsal hand's bones, muscles, and nerves. These variations usually do not impact function significantly.

dorsal hand surface anatomy: *Gross Anatomy: The Big Picture, Second Edition*, SMARTBOOK™ David A. Morton, K. Bo Foreman, Kurt H. Albertine, 2011-06-14 Get the BIG PICTURE of Gross Anatomy in the context of healthcare – and zero-in on what you really need to know to ace the course and board exams! Gross Anatomy: The Big Picture is the perfect bridge between review and textbooks. With an emphasis on what you truly need to know versus “what’s nice to know,” it features 450 full-color illustrations that give you a complete, yet concise, overview of essential anatomy. The book’s user-friendly presentation consists of text on the left-hand page and beautiful full-color illustrations on the right-hand page. In this way, you get a “big picture” of anatomy principles, delivered one concept at a time -- making them easier to understand and retain. Striking the perfect balance between illustrations and text, Gross Anatomy: The Big Picture features: High-yield review questions and answers at the end of each chapter Numerous summary tables and figures that encapsulate important information 450 labeled and explained full-color illustrations A final exam featuring 100 Q&As Important clinically-relevant concepts called to your attention by convenient icons Bullets and numbering that break complex concepts down to easy-to-remember points

dorsal hand surface anatomy: *Musculoskeletal Diseases 2021-2024* Juerg Hodler, Rahel A. Kubik-Huch, Gustav K. von Schulthess, 2021 This open access book focuses on imaging of the musculoskeletal diseases. Over the last few years, there have been considerable advances in this area, driven by clinical as well as technological developments. The authors are all internationally renowned experts in their field. They are also excellent teachers, and provide didactically outstanding chapters. The book is disease-oriented and covers all relevant imaging modalities, with particular emphasis on magnetic resonance imaging. Important aspects of pediatric imaging are also included. IDKD books are completely re-written every four years. As a result, they offer a comprehensive review of the state of the art in imaging. The book is clearly structured with learning objectives, abstracts, subheadings, tables and take-home points, supported by design elements to help readers easily navigate through the text. As an IDKD book, it is particularly valuable for general radiologists, radiology residents, and interventional radiologists who want to update their diagnostic knowledge, and for clinicians interested in imaging as it relates to their specialty.

dorsal hand surface anatomy: *Orthopedics of the Upper and Lower Limb* K. Mohan Iyer, Wasim S. Khan, 2020-07-07 The second edition of this book provides a practical guide to the latest diagnostic and therapeutic techniques in orthopedics for both the upper and lower limb. Extensively revised chapters provide detailed step-by-step instructions on how to perform basic clinical and surface, anatomy examinations on joints including the hand, elbow and ankle. The application of relevant surgical procedures and post-operative management techniques are also detailed. New topics covered include cruciate ligament injuries, and robot assisted surgery. Orthopedics of the Upper and Lower Limb is an ideal resource for trainees and junior surgeons seeking an easy to follow clinical manual on how to successfully diagnose and treat patients with orthopedic disorders

affecting both limbs. It is also of use to the experienced practitioner seeking a detailed resource on the latest advances in the field.

dorsal hand surface anatomy: *Encyclopedia of Biometrics* Stan Z. Li, 2009-08-27 With an A-Z format, this encyclopedia provides easy access to relevant information on all aspects of biometrics. It features approximately 250 overview entries and 800 definitional entries. Each entry includes a definition, key words, list of synonyms, list of related entries, illustration(s), applications, and a bibliography. Most entries include useful literature references providing the reader with a portal to more detailed information.

dorsal hand surface anatomy: Postgraduate Orthopaedics Paul A. Banaszkiewicz, Deary F. Kader, 2012-08-16 The must-have book for candidates preparing for the oral component of the FRCS (Tr and Orth).

dorsal hand surface anatomy: *Pocket Tutor Surface Anatomy* Richard Tunstall, S Ali Mirjalili, 2019-10-31 Titles in the Pocket Tutor series give practical guidance at a highly-affordable price on subjects that medical students, foundation doctors and a range of other practitioners need help with 'on the go'. The highly-structured, bite-size content helps novices combat the fear factor associated with day-to-day clinical training, and provides a handy reference that students and junior doctors can carry with them at all times. Pocket Tutor Surface Anatomy is an indispensable guide to a subject that is increasingly important on today's medical courses and a crucial preamble to the study of clinical skills and procedures, indeed to the study of all medicine and surgery. Key Features: Logical, sequential content: introduction to the principles of living anatomy, then chapters devoted to individual regions, with each sub-region illustrated by specially commissioned photographs featuring ghosted underlying structures Each region (e.g. Upper Limb) described in a consistent manner: Introduction & Core Features which focuses on Arteries & Veins, Nerves & Dermatomes and Core Landmarks; then for each subregion (e.g. Shoulder & Arm) Bones Joints & Ligaments, Muscles Tendons & Regions, and Neurovascular & Lymph Changes to second edition: New chapter on paediatric surface anatomy highlights the anatomical differences in children and how they vary during development 15+ new and improved radiological images match surface markings to underlying structures More sites of nerve injury, surgical incision lines and normal/pathological variation added to surface anatomy photos correlate anatomical landmarks to clinical practice Chapters reordered from head to toe to provide a more logical and accessible ordering of content Previous edition (9781907816178) published 2012.

dorsal hand surface anatomy: *Emergency Orthopedics Handbook* Daniel Purcell, Sneha A. Chinai, Brandon R. Allen, Moira Davenport, 2019-04-04 This handbook provides a comprehensive, yet succinct guide to the evaluation, diagnosis, and treatment of various musculoskeletal/extremity disorders in the emergency department. It covers a wide variety of common patient presentations, advanced imaging interpretation, proper anesthetic implementation, and associated extremity reduction/immobilization techniques. Richly illustrated, it assists clinical decision making with high-yield facts, essential figures, and step-by-step procedural instruction. Emergency Orthopedics Handbook is an indispensable resource for all medical professionals that manage emergent orthopedic, musculoskeletal, and local extremity injury care.

dorsal hand surface anatomy: Lister's The Hand Paul John Smith, Paul Smith, Graham Lister, 2002 The new edition of this classic text describes in detail the diagnostic techniques of all disorders of the hand and wrist, and the indications for surgery (or other treatment) for each disorder. The only book available on diagnosis and indications for hand surgery, it covers injury, reconstruction, compression, inflammation, swelling, congenital disorders, and more. In addition, it is extensively cross-referenced to the current edition of Green's OPERATIVE HAND SURGERY, so that once a diagnosis has been reached, the reader may refer to the relevant section of Green for full operative details. With nearly 1,400 black-and-white photos and over 100 line illustrations, Lister's THE HAND, 4TH EDITION provides a detailed and thorough review of all aspects of the diagnosis and indications for treatment in hand surgery.

dorsal hand surface anatomy: *Anatomy and Physiology* J. Gordon Betts, Peter DeSaix, Jody E.

Johnson, Oksana Korol, Dean H. Kruse, Brandon Poe, James A. Wise, Mark Womble, Kelly A. Young, 2013-04-25

dorsal hand surface anatomy: Handbook of Upper Extremity Examination Roger Pillemer, 2021-11-20 In addition to complementary radiographic imaging, the physical exam is an essential diagnostic element for the orthopedic surgeon. As such, learning to perform this exam thoroughly is of utmost importance to medical students, residents and interns on an orthopedic rotation and in later practice. This practical text succinctly presents all of the necessary information regarding the physical examination of the upper extremity. The hand, wrist, elbow and shoulder are discussed in dedicated thematic sections, with each section comprised of three main chapters. The initial chapter describes the musculoskeletal anatomy and function of the joint, presenting the tests themselves along with the rationale for performing them. The second chapter presents the systematic examinations carried out in every case, and the third chapter describes examinations for specific conditions relating to the joint, including tendinopathies, osteoarthritis, neurological conditions, deformities, and more. Plentiful bullet points and color images throughout the text describe and illustrate each test and physical sign. Convenient and user-friendly, Handbook of Upper Extremity Examination is a valuable, portable guide to this all-important diagnostic tool for students and practitioners alike.

dorsal hand surface anatomy: Outpatient Regenerative Medicine Mario Goisis, 2019-06-05 This book is unique in focusing expressly on regenerative medicine in the aesthetic field. With the aid of more than 400 color pictures, it provides step-by-step descriptions of procedures that can be performed easily in the private practice. The number of people pursuing anti-aging and cosmetic procedures in order to achieve a youthful, healthy, or simply improved aspect is continually increasing. At the same time the available techniques and materials have undergone rapid innovation in terms of both safety and quality. The practitioner no longer looks just at the correction or camouflage of an unwanted feature but rather also aims to address the aging process itself. Regenerative medicine appears to provide a unique and unlimited opportunity in this context. Autologous fat grafting, adipose-derived stem cells, and autologous platelet-rich plasma represent just some of the attractive options that can be used for volume restoration and facial rejuvenation.

dorsal hand surface anatomy: *Atlas of Living & Surface Anatomy for Sports Medicine with DVD E-Book* Philip F. Harris, Craig Ranson, 2016-07-02 This title is a comprehensive, highly illustrated atlas of human living and surface anatomy for effective physical examination of sports injuries. It covers normal surface and living human anatomy on a regional basis in sufficient depth to facilitate effective physical examination and manipulative techniques. Full colour photographs of anatomy and skeletal parts show how to locate and identify structures. - Detailed methodology on how to locate structures, how to palpate them, how to test muscle actions and joint movements and how to detect derangements. - The inclusion of photographs of relevant bony structures and dissections of specific parts of the body to assist in identifying features in the living subject is a unique feature. - Problem-solving case studies employing knowledge of living anatomy. - Full colour throughout.

dorsal hand surface anatomy: Foot and Ankle Sports Orthopaedics Victor Valderrabano, Mark Easley, 2017-02-08 This book provides a comprehensive review of the diagnosis, management and treatment of sports injuries to the foot and ankle. The editors have assembled a list of contributors at the top of their field to define the medical management, treatment and surgery for the most common and highly debilitating sports injuries. Currently, foot and ankle injuries are the most common musculoskeletal injuries, thus this book fills the clear need for a state-of-the art resource that focuses upon this growing area of orthopaedic practice. Foot and Ankle Sports Orthopaedics is highly relevant to orthopaedic surgeons, sports orthopaedic surgeons and medical professionals dealing with sports injuries around the F&A. With clear and didactic information and superb illustrations, this book will prove to be an indispensable learning tool for readers seeking expert guidance to further their surgical skills in this area.

dorsal hand surface anatomy: Human Anatomy Leslie Klennerman, 2015 An understanding of

the structure and function of the human body is vital for anyone studying the medical and health sciences. In this book, Leslie Klenerman provides a clear and accessible overview of the main systems of the human anatomy, illustrated with a number of clear explanatory diagrams.

dorsal hand surface anatomy: Hand Trauma in Clinical Practice Prateush Singh, 2019-04-02 This book comprehensively covers hand trauma from initial presentation to management. Material is presented in an easy to follow practically applicable way, bridging the gap between what trainees encounter during training and what is encountered in a busy emergency department. Topics covered include upper limb anatomy, soft tissue injuries and infections, hand fractures, anaesthesia, and referrals from primary care, with detailed guides provided on how to successfully perform techniques such as digit replantation, extravasation, and locoregional flaps. Hand Trauma in Clinical Practice systematically describes a variety of categories of hand trauma, and plastic and orthopaedic surgical techniques. Therefore, it represents a valuable resource for practising and trainee plastic surgeons, orthopaedic surgeons, and emergency care specialists.

dorsal hand surface anatomy: Atlas of Surgical Anatomy of the Hand Eduardo Zancolli, Elbio P. Cozzi, 1992 An atlas of hand and wrist dissections which covers tendons, joints, nerves, muscles and vascular systems. Illustrated with full-colour photographs of dissections and detailed drawings of micro-anatomy, this text should be of interest to hand surgeons, plastic surgeons and orthopaedic surgeons.

dorsal hand surface anatomy: Field's Anatomy, Palpation, and Surface Markings Derek Field, Jane S. Owen Hutchinson, 2006-01-01 The thoroughly updated edition of this classic text covers the palpation and surface marking techniques of whole body including: upper and lower limb, head and neck, thorax, and abdomen. Each body section is broken down to further describe bones, joints, muscles, nerves, arteries, and veins, and includes a review question page at the end of every chapter. This book enables the readers' ability to identify, understand and palpate structures through intact skin and aids the practitioner in the assessment and diagnosis of conditions using manual contact techniques. Revised chapter on the principles and practice of palpation provide the most current information on best practices. Contains clinical advice and information on sports injuries and accessory movements. Details anatomy at every layer with high-quality photographs showing the surface anatomy and detailed drawings depicting corresponding structures below the surface. High-quality, full-color illustrations make content more easily understandable by clearly illustrating the topic. Review questions and illustrations at the end of each chapter provide users with an opportunity to assess their knowledge and easily study.

dorsal hand surface anatomy: Field's Anatomy, Palpation and Surface Markings - E-Book Derek Field, Jane Owen Hutchinson, 2012-08-14 Now in its fifth edition, this reliable resource continues to be a practical guide to identification and palpation of significant anatomical landmarks and structures. With a combination of clear text, drawings and photographs it helps the student to acquire knowledge of structures and movements palpable below the surface and to develop their tactile skills. The new edition now incorporates educational aids such as full colour photographs and drawings along with access to an online resource of 100s of self-assessment questions which gives the student the opportunity to check their knowledge and receive feedback. - Introductory chapter on the principles and practice of palpation vital to background study - Step-by-step guide to identification and palpation of structures - Facilitates learning by providing a clear and concise approach - Offers basic information on accessory movements - Full colour throughout - Enhanced photographs and artwork - Self-assessment online via Elsevier's Evolve Learning Resources - log on to <http://evolve.elsevier.com/Field/anatomy> to access: - Over 140 drag and drop questions - Just under 600 self-answer questions with feedback provided - Bank of 250 images

dorsal hand surface anatomy: Musculoskeletal Imaging Volume 2 Mihra S. Taljanovic, Imran M. Omar, Kevin B. Hoover, Tyson S. Chadaz, 2019 Musculoskeletal Imaging Volume 2 summarizes the key information related to metabolic, infectious and congenital diseases; internal derangement of the joints; and arthrography and ultrasound. Succinct, structured overviews of each

pathology are ideal for use by radiology residents during their musculoskeletal rotations and for residents, fellows, and practicing radiologists for board exam preparation or for daily clinical reference.

dorsal hand surface anatomy: *Instant Anatomy* Robert H. Whitaker, Neil R. Borley, 2016-02-22 *Instant Anatomy* presents anatomy and anatomical relationships in a simple, unique, schematic manner to aid the speedy understanding and retrieval of anatomical facts. It shows structures such as nerves and blood vessels in their entirety, unlike the partial, regional presentations given in most textbooks. Covering the major aspects of anatomy, each section presents the relevant structures in double page spreads, with clear, full-colour diagrams on the left and concise text for each structure on the right. This new fifth edition includes more surface anatomy such as new myotome maps, bones of the hands and feet, principles of movement at shoulder and hip and images to clarify the understanding of the inguinal region and the lesser sac of the stomach. Ideal for use alongside a core anatomy textbook, *Instant Anatomy* is the perfect quick reference guide for medical students, surgeons, radiologists and those in many other specialties. The companion website at www.instantanatomy.net with its podcasts and wide ranging multiple choice questions provide invaluable exam preparation.

dorsal hand surface anatomy: Surface Anatomy John S. P. Lumley, 2008-06-11 This innovative and highly praised book describes the visible and palpable anatomy that forms the basis of clinical examination. The first chapter considers the anatomical terms needed for precise description of the parts of the body and movements from the anatomical positions. The remaining chapters are regionally organised and colour photographs demonstrate visible anatomy. Many of the photographs are reproduced with numbered overlays, indicating structures that can be seen, felt, moved or listened to. The surface markings of deeper structures are indicated together with common sites for injection of local anaesthetic, accessing blood vessels, biopsying organs and making incisions. The accompanying text describes the anatomical features of the illustrated structures. - Over 250 colour photographs with accompanying line drawings to indicate the position of major structures. - The seven regionally organised chapters cover all areas of male and female anatomy. - The text is closely aligned with the illustrations and highlights the relevance for the clinical examination of a patient. - Includes appropriate radiological images to aid understanding. - All line drawings now presented in colour to add clarity and improve the visual interpretation. - Includes 20 new illustrations of palpable and visible anatomy. - Revised text now more closely tied in with the text and with increasing emphasis on clinical examination of the body.

dorsal hand surface anatomy: *Gray's Atlas of Anatomy E-Book* Richard L. Drake, A. Wayne Vogl, Adam W. M. Mitchell, Richard Tibbitts, Paul Richardson, 2020-02-27 Clinically focused, consistently and clearly illustrated, and logically organized, *Gray's Atlas of Anatomy*, the companion resource to the popular *Gray's Anatomy for Students*, presents a vivid, visual depiction of anatomical structures. Stunning illustrations demonstrate the correlation of structures with clinical images and surface anatomy - essential for proper identification in the dissection lab and successful preparation for course exams. - Build on your existing anatomy knowledge with structures presented from a superficial to deep orientation, representing a logical progression through the body. - Identify the various anatomical structures of the body and better understand their relationships to each other with the visual guidance of nearly 1,000 exquisitely illustrated anatomical figures. - Visualize the clinical correlation between anatomical structures and surface landmarks with surface anatomy photographs overlaid with anatomical drawings. - Recognize anatomical structures as they present in practice through more than 270 clinical images - including laparoscopic, radiologic, surgical, ophthalmoscopic, otoscopic, and other clinical views - placed adjacent to anatomic artwork for side-by-side comparison. - Gain a more complete understanding of the inguinal region in women through a brand-new, large-format illustration, as well as new imaging figures that reflect anatomy as viewed in the modern clinical setting. - Evolve Instructor site with an image and video collection is available to instructors through their Elsevier sales rep or via request at <https://evolve.elsevier.com>.

dorsal hand surface anatomy: Human Hand Function Lynette A. Jones, Susan J. Lederman, 2006-04-20 Surveying normal hand function in healthy individuals, this book presents a conceptual framework for analysing what is known about it. It organises human-hand research on a continuum that ranges from activities that are sensory to those with a strong motor component. It is useful for researchers in neuroscience, cognitive science, and gerontology.

dorsal hand surface anatomy: Ultrasound Guidance in Regional Anaesthesia Peter Marhofer, 2010-09-09 Ultrasonographic guidance for regional anaesthetic blocks is an innovative technique that allows for the direct visualization of nerves, adjacent structures and the position of the needle, as well as for the precise observation of the spread of local anaesthetic. The advantages of the technique allow for the exact administration of moderate volumes of local anaesthetic, reducing the risk of complications. Written by a physician with 16 years' experience in ultrasound-guided regional anaesthesia, this second edition of the well-received practical handbook provides a concise summary of the basics of ultrasound technology and the most recent techniques in the use of ultrasound to guide peripheral nerve blocks, focusing specifically on ultrasound-guided peripheral nerve block techniques. All chapters have been carefully revised to provide the most recent knowledge in the topic of ultrasound in regional anaesthesia. A strong focus has still been attached on anatomical descriptions and subsequent practical implementations. Paediatric applications are now included in this new edition to aid paediatric anaesthesiologists, as well as the incorporation of neuraxial techniques to complete the entire topic. With illustrated colour images throughout, this book is highly relevant to anaesthesiologists and pain specialists with an interest in regional anaesthesia.

dorsal hand surface anatomy: The Ulnar Nerve Giuliano Gentili, Mario Di Napoli, 2016-11-25 This book systematically reviews sensory and motor nerve conduction studies on the ulnar nerve, from pilot human studies of peripheral nerve conduction in the 1950s through to the most recent scientific evidence. Precise descriptions are provided of approx. 70 nerve conduction techniques that were reproduced in the laboratory, with organization of the techniques according to practical criteria for ease of reference. Particular attention is devoted to those techniques that have shown higher sensitivity and specificity in diagnosis of compressive mononeuropathies, such as ulnar neuropathy at the elbow or wrist. Normal and pathological values derived from the original articles and the subsequent literature are presented, and the wealth of illustrative material facilitates comprehension and reproduction of each technique. The volume is completed by a detailed, well-illustrated glossary explaining the more commonly used terms in electrodiagnostic medicine. This book will appeal to novice and experienced neurologists, students, clinical neurophysiology technicians, and rehabilitation physicians. It represents a logical extension of the volumes on the median nerve recently published by Springer.

dorsal hand surface anatomy: The Brachial Plexus Robert S. Boome, 1997 Designed for hand, orthopaedic and general surgeons, and for physical therapists, this book is concerned with the brachial plexus.

dorsal hand surface anatomy: Manual of Nerve Conduction Study and Surface Anatomy for Needle Electromyography Hang J. Lee, Joel A. DeLisa, 2005 This manual is a practical, illustrated how-to guide to the proper techniques and electrode placements for common nerve conduction studies. The first section describes each nerve conduction study, including placement of electrodes, typical electromyography equipment settings, normal values, and pearls and pitfalls. The second section provides detailed coverage of surface anatomy for needle electromyography and shows where to place the needles for each muscle. More than 200 clear photographs demonstrate correct placement of needle electrodes. Chapters in each section follow a consistent sequence and are written in outline format to help readers find information quickly.

dorsal hand surface anatomy: Practical Anatomy John Clement Heisler, 1912

dorsal hand surface anatomy: Atlas of Clinical Gross Anatomy Kenneth P. Moses, Pedro B. Nava, John C. Banks, Darrell K. Petersen, 2012-05-07 Atlas of Clinical Gross Anatomy uses over 500 incredibly well-executed and superb dissection photos and illustrations to guide you through all the key structures you'll need to learn in your gross anatomy course. This medical textbook helps you

master essential surface, gross, and radiologic anatomy concepts through high-quality photos, digital enhancements, and concise text introductions throughout. Get a clear understanding of surface, gross, and radiologic anatomy with a resource that's great for use before, during, and after lab work, in preparation for examinations, and later on as a primer for clinical work. Learn as intuitively as possible with large, full-page photos for effortless comprehension. No more confusion and peering at small, closely cropped pictures! Easily distinguish highlighted structures from the background in each dissection with the aid of digitally color-enhanced images. See structures the way they present in the anatomy lab with specially commissioned dissections, all done using freshly dissected cadavers prepared using low-alcohol fixative. Bridge the gap between gross anatomy and clinical practice with clinical correlations throughout. Master anatomy efficiently with one text covering all you need to know, from surface to radiologic anatomy, that's ideal for shortened anatomy courses. Review key structures quickly thanks to detailed dissection headings and unique icon navigation. Access the full text and self assessment questions at studentconsult.com.

dorsal hand surface anatomy: Laboratory Manual for Anatomy and Physiology Connie Allen, Valerie Harper, 2011-01-05 The Laboratory Manual for Anatomy and Physiology by Allen and Harper presents material in a clear and concise way. It is very interactive and contains activities and experiments that enhance readers' ability to both visualize anatomical structures and understand physiological topics. Lab exercises are designed to require readers to first apply information they learned and then to critically evaluate it. All lab exercises promote group learning and the variety offers learning experiences for all types of learners (visual, kinesthetic, and auditory). Additionally, the design of the lab exercises makes them easily adaptable for distance learning courses.

dorsal hand surface anatomy: Grabb and Smith's Plastic Surgery: eBook with Multimedia Kevin C. Chung, 2024-09-05 The definitive text for medical students and residents in plastic surgery, Grabb and Smith's Plastic Surgery, Ninth Edition, covers every aspect of this challenging field in up-to-date, easy-to-understand detail. Superb illustrations, convenient key points, and relevant review questions help you develop a deeper understanding of basic principles and prepare effectively for the In-Training Exam (ITE) and other certification exams. Dr. Kevin C. Chung leads a team of expert contributing authors to create a fully revised resource that also serves as a reference for practicing plastic surgeons to refresh knowledge and to enhance competency in various topics. Coverage includes all areas of plastic surgery: basic science, principles and techniques, skin and soft tissue topics, congenital anomalies and pediatric plastic surgery, head and neck surgery, aesthetic surgery, breast surgery, body contouring, hand surgery, and trunk and lower extremity surgery.

dorsal hand surface anatomy: Freehand Figure Drawing for Illustrators David H. Ross, 2015-07-28 Draw the Human Figure Anywhere, Anytime For today's in-demand comic creators, animators, video game artists, concept designers, and more, being able to quickly draw the human figure in a variety of action-packed poses is a requirement. But what do you do if you don't have models or photographic reference readily available? In Freehand Figure Drawing for Illustrators, artist and instructor David H. Ross provides an alternative solution, showing you how to master freehand figure drawing without visual reference by using a modern twist on the classic technique of blocking out the human figure in mannequin form. Step-by-step lessons guide illustrators from basic poses (standing, running, jumping) to extreme motions (throwing punches, high kicking). For on-the-go artists, Freehand Figure Drawing for Illustrators allows you complete freedom to bring your figures to life at any time.

dorsal hand surface anatomy: Sports Injuries Mahmut Nedim Doral, Jon Karlsson, 2015-06-29 Sports Injuries: Prevention, Diagnosis, Treatment and Rehabilitation covers the whole field of sports injuries and is an up-to-date guide for the diagnosis and treatment of the full range of sports injuries. The work pays detailed attention to biomechanics and injury prevention, examines the emerging treatment role of current strategies and evaluates sports injuries of each part of musculoskeletal system. In addition, pediatric sports injuries, extreme sports injuries, the role of physiotherapy, and future developments are extensively discussed. All those who are involved in the care of patients with sports injuries will find this textbook to be an invaluable, comprehensive, and up-to-date

reference.

dorsal hand surface anatomy: Musculoskeletal Assessment Hazel M. Clarkson, 2000 Completely revised and updated, this edition presents the principles and methodology of assessing both joint range of motion (ROM)/goniometry and manual muscle strength for the head, neck, trunk, and extremities. Each chapter is devoted to a separate anatomical region and provides knowledge of pertinent surface anatomy and deep anatomy. Excellent photography and illustrations enhance comprehension of techniques and serve as a self-learning tool. New to this edition: New vertical format; second-color added to line art; 200 new photographs; detailed coverage of ROM and muscle length assessment and measurement for each body region; comprehensive coverage of end feels for each joint motion; and chapter relating assessment methods to treatment techniques and activities of daily living. A useful resource for assessment and treatment!

dorsal hand surface anatomy: Handbook of Fingerprint Recognition Davide Maltoni, Dario Maio, Anil K. Jain, Salil Prabhakar, 2006-04-06 A major new professional reference work on fingerprint security systems and technology from leading international researchers in the field. Handbook provides authoritative and comprehensive coverage of all major topics, concepts, and methods for fingerprint security systems. This unique reference work is an absolutely essential resource for all biometric security professionals, researchers, and systems administrators.

dorsal hand surface anatomy: *Anatomy & Physiology* Lindsay Biga, Devon Quick, Sierra Dawson, Amy Harwell, Robin Hopkins, Joel Kaufmann, Mike LeMaster, Philip Matern, Katie Morrison-Graham, Jon Runyeon, 2019-09-26 A version of the OpenStax text

dorsal hand surface anatomy: *Roenigk & Roenigk's Dermatologic Surgery* Randall K. Roenigk, Henry H. Roenigk, 1996-01-23 Maintaining and updating the many features that made the First Edition so popular, the Second Edition of this highly lauded reference surveys new and established dermatologic surgical procedures-presenting a unique, all-encompassing approach to dermatologic surgery.

dorsal hand surface anatomy: *Regional anatomy, in its relation to medicine and surgery* George McClellan, 1890

dorsal hand surface anatomy: Plastic and Reconstructive Surgery Maria Z. Siemionow, 2015-01-12 There is a paradigm shift in plastic and reconstructive surgery from the interest of developing new surgical techniques into the application of new technologies via research based studies on stem cells, tissue engineering and new field of reconstructive transplantation such as e.g. face, hand or larynx transplants. This approach is relatively novel and introduced to plastic surgery within past decade. Thus there is an urgent need to facilitate access to this new knowledge which was not traditionally a part of plastic surgery curriculum. The most efficient way of introducing these new approaches is via presentation of pertinent to different fields (stem cell, transplantation, nerve regeneration, tissue engineering) experimental models which can be used as a tool to develop technologies of interest by different groups of surgeons. These surgical specialties which will be interested and benefit from the book include: plastic and reconstructive surgeons, microsurgeons, hand surgeons, orthopaedic surgeons, neurosurgeons and transplant surgeons.

dorsal hand surface anatomy: *Harwood-Nuss' Clinical Practice of Emergency Medicine* Allan B. Wolfson, Gregory W. Hendey, Louis J. Ling, Carlo L. Rosen, Jeffrey J. Schaidler, Ghazala Q. Sharieff, 2012-09-11 Organized for easy reference, this comprehensive, concise, and clinically focused text covers all aspects of emergency medicine. Chapters follow a consistent, structured format—clinical presentation, differential diagnosis, evaluation, management, and disposition with highlighted critical interventions and common pitfalls. In this edition, the Pain and Pain Management section is now at the front of the book, since a large percentage of emergency department patients present with pain-related complaints. The Trauma section now follows the High-Risk Chief Complaint section. A new two-color design will help readers find critical elements of each chapter easily. A companion Website will include the fully searchable text, more than 400 self-assessment questions with answers, and additional images and tables.

DORSAL Definition & Meaning | Dictionary.com

Dorsal definition: of, relating to, or situated at the back, or dorsum.. See examples of DORSAL used in a sentence.

Dorsal and Ventral: What Are They, Differences, and More

Feb 6, 2025 · On a human body, dorsal refers to the back, or posterior, portion of the body, whereas ventral, or anterior, refers to the front part of the body. The terms dorsal and ventral ...

DORSAL Definition & Meaning - Merriam-Webster

Dorsal descends from Latin dorsum ("back"), which also gave us dossier (via French, for a bundle of documents labeled on the back) and reredos ("an ornamental screen or partition wall behind ...

Dorsal - Wikipedia

Dorsal (from Latin dorsum 'back') may refer to: Dorsal (anatomy), an anatomical term of location referring to the back or upper side of an organism or parts of an organism

DORSAL | definition in the Cambridge English Dictionary

DORSAL meaning: 1. of, on, or near the back of an animal: 2. of, on, or near the back of an animal: . Learn more.

dorsal - Wiktionary, the free dictionary

3 days ago · dorsal (comparative more dorsal, superlative most dorsal) (anatomy, zootomy) With respect to, or concerning the side in which the backbone is located, or the analogous side of ...

Dorsal | definition of dorsal by Medical dictionary

dorsal Relating to the back or towards the back. Compare VENTRAL. Collins Dictionary of Medicine © Robert M. Youngson 2004, 2005

DORSAL definition and meaning | Collins English Dictionary

It normally slithers into the gills of larger fish and erects a sharp dorsal spine to lodge itself into place.

dorsal adjective - Definition, pictures, pronunciation and usage ...

Definition of dorsal adjective in Oxford Advanced Learner's Dictionary. Meaning, pronunciation, picture, example sentences, grammar, usage notes, synonyms and more.

dorsal - WordReference.com Dictionary of English

Anatomy, Zoology of, relating to, or situated at the back of a fish: the dorsal fin of the shark. Anatomy situated on or toward the upper side of the body, equivalent to the back in humans.

DORSAL Definition & Meaning | Dictionary.c...

Dorsal definition: of, relating to, or situated at the back, or dorsum.. See examples of ...

Dorsal and Ventral: What Are They, Differe...

Feb 6, 2025 · On a human body, dorsal refers to the back, or posterior, portion of the ...

DORSAL Definition & Meaning - Merriam-W...

Dorsal descends from Latin dorsum ("back"), which also gave us dossier (via French, ...

Dorsal - Wikipedia

Dorsal (from Latin dorsum 'back') may refer to: Dorsal (anatomy), an anatomical term of ...

DORSAL | definition in the Cambridge English ...

DORSAL meaning: 1. of, on, or near the back of an animal: 2. of, on, or near the back of an ...

[Back to Home](#)