Hand Surface Anatomy Dorsal



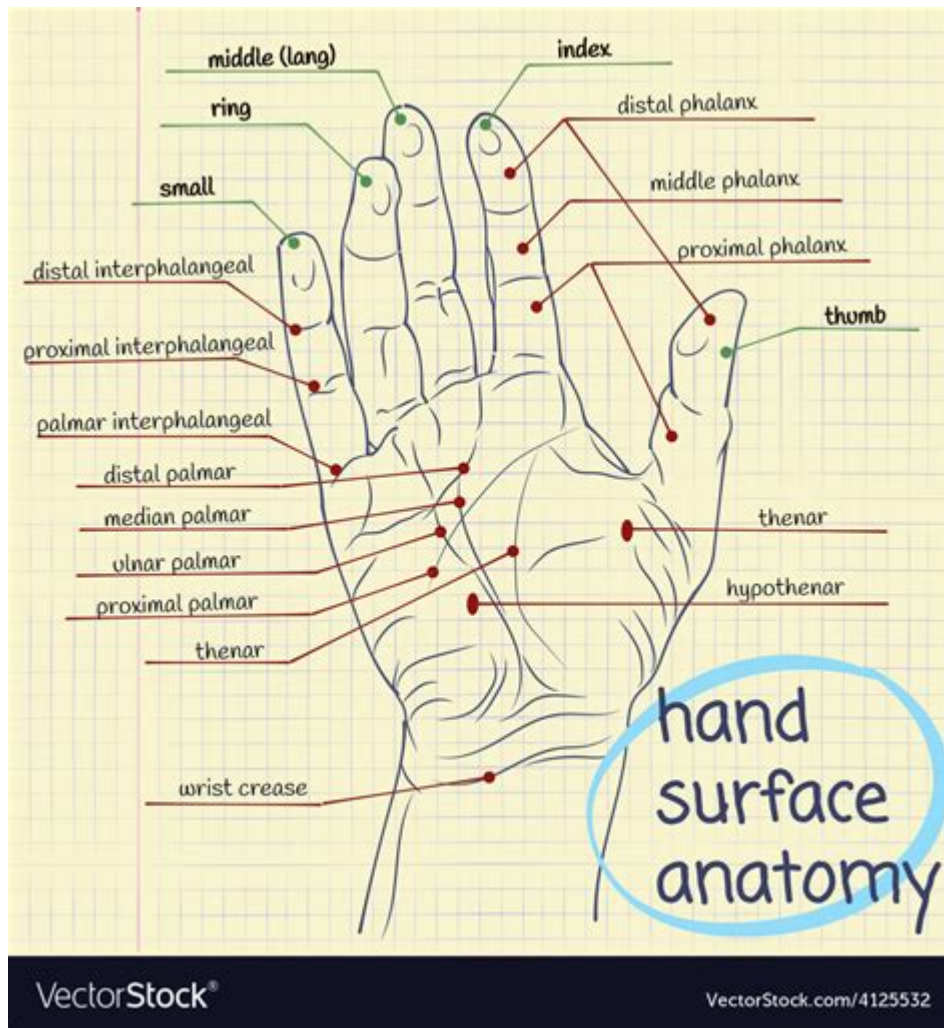

Hand Surface Anatomy Dorsal: A Comprehensive Guide

Understanding the dorsal surface of the hand—its bones, muscles, tendons, nerves, and vasculature—is crucial for healthcare professionals, artists, and anyone interested in human anatomy. This comprehensive guide delves into the intricate details of hand surface anatomy dorsal, providing a detailed, visual, and accessible understanding of this complex region. We'll explore the key anatomical structures, their functions, and clinical relevance, ensuring you gain a thorough grasp of this essential topic. Prepare to delve into the fascinating world of the hand's dorsal surface!

Bones of the Dorsal Hand

The dorsal aspect of the hand is primarily defined by the skeletal framework of the carpals, metacarpals, and phalanges.

Carpal Bones:

Eight carpal bones arranged in two rows form the wrist's foundation. Their complex arrangement contributes to the hand's dexterity and range of motion. Understanding their individual positions and articulations is critical for diagnosing wrist injuries. We will not delve into the individual names and positions of each carpal bone here, as that would be excessively detailed for this general overview. More specialized resources can provide this level of detail.

Metacarpals:

Five metacarpal bones radiate from the carpals, forming the palm's skeletal structure. Their dorsal surfaces are easily palpable, particularly when the hand is extended. The shape and articulation of the metacarpals contribute significantly to the hand's ability to grasp and manipulate objects.

Phalanges:

The fourteen phalanges (proximal, middle, and distal) form the fingers. Each finger (except the thumb, which has two) has three phalanges. The dorsal surfaces of the phalanges are readily visible and easily assessed clinically.

Muscles and Tendons of the Dorsal Hand

The dorsal hand's movement is facilitated by a complex interplay of muscles and their associated tendons. Many of these muscles originate in the forearm and insert onto the bones of the hand.

Extensor Tendons:

Several extensor tendons traverse the dorsal aspect of the wrist and hand, enabling finger extension,

abduction, and adduction. These tendons are easily visible and palpable, especially during active extension of the fingers. Understanding their course is crucial for diagnosing tendon injuries like De Quervain's tenosynovitis or mallet finger.

Extensor Retinaculum:

This strong fibrous band holds the extensor tendons in place as they cross the wrist, preventing bowstringing. Its integrity is vital for maintaining proper hand function.

Intrinsic Hand Muscles:

While many dorsal hand muscles originate in the forearm, some intrinsic muscles contribute to fine motor control and hand movements. These are less prominent on the dorsal surface compared to the extensor tendons.

Nerves and Blood Vessels of the Dorsal Hand

The dorsal hand receives its innervation and blood supply from various sources, creating a complex network crucial for its function and sensitivity.

Dorsal Sensory Nerves:

The radial nerve is the primary nerve supplying sensory innervation to the dorsal hand. Its branches, including the superficial radial nerve, provide sensation to different areas of the hand and fingers. Understanding the dermatomes of the radial nerve is essential for diagnosing nerve damage.

Dorsal Arterial Supply:

The dorsal hand's blood supply originates from the dorsal carpal arch, a network of arteries providing blood to the hand's dorsal structures. This network's complexity ensures a resilient blood supply even with potential injury or blockage in individual arteries.

Dorsal Veins:

The dorsal venous network drains blood from the hand, ultimately contributing to the systemic circulation. These veins are frequently used for intravenous access.

Clinical Relevance of Dorsal Hand Anatomy

Knowledge of dorsal hand anatomy is essential in several clinical settings:

Diagnosis and treatment of fractures: Accurate identification of fractured bones is crucial for appropriate treatment.

Management of tendon injuries: Understanding the course of extensor tendons helps in diagnosing and treating injuries such as tendonitis and ruptures.

Nerve compression syndromes: Knowledge of the radial nerve's anatomy aids in diagnosing and treating conditions like carpal tunnel syndrome (although this primarily affects the palmar side, understanding the radial nerve is still crucial for a complete assessment).

Surgical procedures: Surgeons need a thorough understanding of dorsal hand anatomy to perform various procedures successfully.

Conclusion

Mastering the intricacies of hand surface anatomy dorsal is a journey into a fascinating and complex area of human anatomy. By understanding the interplay of bones, muscles, tendons, nerves, and blood vessels, we gain a deep appreciation for the hand's remarkable functionality and the clinical implications of injury or disease within this region. This knowledge is invaluable across numerous disciplines, from medicine to art, and even for everyday life.

Frequently Asked Questions (FAQs)

1. What is the difference between the dorsal and palmar aspects of the hand? The dorsal aspect is the back of the hand, while the palmar aspect is the palm. They differ significantly in their anatomical structures and functions.
2. What are the most common injuries affecting the dorsal hand? Common injuries include fractures of the metacarpals and phalanges, extensor tendon injuries, and lacerations.

3. How can I visualize the dorsal hand anatomy better? Utilize anatomical atlases, interactive 3D models, and real-life observation (with appropriate ethical considerations).
4. Are there specific diagnostic imaging techniques used for assessing the dorsal hand? X-rays are commonly used to assess fractures, while ultrasound and MRI can visualize soft tissues like tendons and nerves.
5. What are the key landmarks used to locate specific structures on the dorsal hand during a physical examination? Key landmarks include the extensor tendons, metacarpophalangeal joints, and the anatomical snuffbox.

hand surface anatomy dorsal: Musculoskeletal Diseases 2021-2024 Juerg Hodler, Rahel A. Kubik-Huch, Gustav K. von Schulthess, 2021 This open access book focuses on imaging of the musculoskeletal diseases. Over the last few years, there have been considerable advances in this area, driven by clinical as well as technological developments. The authors are all internationally renowned experts in their field. They are also excellent teachers, and provide didactically outstanding chapters. The book is disease-oriented and covers all relevant imaging modalities, with particular emphasis on magnetic resonance imaging. Important aspects of pediatric imaging are also included. IDKD books are completely re-written every four years. As a result, they offer a comprehensive review of the state of the art in imaging. The book is clearly structured with learning objectives, abstracts, subheadings, tables and take-home points, supported by design elements to help readers easily navigate through the text. As an IDKD book, it is particularly valuable for general radiologists, radiology residents, and interventional radiologists who want to update their diagnostic knowledge, and for clinicians interested in imaging as it relates to their specialty.

hand surface anatomy dorsal: Orthopedics of the Upper and Lower Limb K. Mohan Iyer, Wasim S. Khan, 2020-07-07 The second edition of this book provides a practical guide to the latest diagnostic and therapeutic techniques in orthopedics for both the upper and lower limb. Extensively revised chapters provide detailed step-by-step instructions on how to perform basic clinical and surface, anatomy examinations on joints including the hand, elbow and ankle. The application of relevant surgical procedures and post-operative management techniques are also detailed. New topics covered include cruciate ligament injuries, and robot assisted surgery. Orthopedics of the Upper and Lower Limb is an ideal resource for trainees and junior surgeons seeking an easy to follow clinical manual on how to successfully diagnose and treat patients with orthopedic disorders affecting both limbs. It is also of use to the experienced practitioner seeking a detailed resource on the latest advances in the field.

hand surface anatomy dorsal: Encyclopedia of Biometrics Stan Z. Li, 2009-08-27 With an A-Z format, this encyclopedia provides easy access to relevant information on all aspects of biometrics. It features approximately 250 overview entries and 800 definitional entries. Each entry includes a definition, key words, list of synonyms, list of related entries, illustration(s), applications, and a bibliography. Most entries include useful literature references providing the reader with a portal to more detailed information.

hand surface anatomy dorsal: Postgraduate Orthopaedics Paul A. Banaszkiwicz, Deary F. Kader, 2012-08-16 The must-have book for candidates preparing for the oral component of the FRCS (Tr and Orth).

hand surface anatomy dorsal: Last's Anatomy Mcminn, 2003-10

hand surface anatomy dorsal: Emergency Orthopedics Handbook Daniel Purcell, Sneha A. Chinai, Brandon R. Allen, Moira Davenport, 2019-04-04 This handbook provides a comprehensive, yet succinct guide to the evaluation, diagnosis, and treatment of various musculoskeletal/extremity disorders in the emergency department. It covers a wide variety of common patient presentations, advanced imaging interpretation, proper anesthetic implementation, and associated extremity

reduction/immobilization techniques. Richly illustrated, it assists clinical decision making with high-yield facts, essential figures, and step-by-step procedural instruction. Emergency Orthopedics Handbook is an indispensable resource for all medical professionals that manage emergent orthopedic, musculoskeletal, and local extremity injury care.

hand surface anatomy dorsal: Practical Anatomy John Clement Heisler, 1912

hand surface anatomy dorsal: *Lister's The Hand* Paul John Smith, Paul Smith, Graham Lister, 2002 The new edition of this classic text describes in detail the diagnostic techniques of all disorders of the hand and wrist, and the indications for surgery (or other treatment) for each disorder. The only book available on diagnosis and indications for hand surgery, it covers injury, reconstruction, compression, inflammation, swelling, congenital disorders, and more. In addition, it is extensively cross-referenced to the current edition of Green's OPERATIVE HAND SURGERY, so that once a diagnosis has been reached, the reader may refer to the relevant section of Green for full operative details. With nearly 1,400 black-and-white photos and over 100 line illustrations, Lister's THE HAND, 4TH EDITION provides a detailed and thorough review of all aspects of the diagnosis and indications for treatment in hand surgery.

hand surface anatomy dorsal: *Anatomy and Physiology* J. Gordon Betts, Peter DeSaix, Jody E. Johnson, Oksana Korol, Dean H. Kruse, Brandon Poe, James A. Wise, Mark Womble, Kelly A. Young, 2013-04-25

hand surface anatomy dorsal: *Gross Anatomy: The Big Picture, Second Edition, SMARTBOOK™* David A. Morton, K. Bo Foreman, Kurt H. Albertine, 2011-06-14 Get the BIG PICTURE of Gross Anatomy in the context of healthcare – and zero-in on what you really need to know to ace the course and board exams! Gross Anatomy: The Big Picture is the perfect bridge between review and textbooks. With an emphasis on what you truly need to know versus “what’s nice to know,” it features 450 full-color illustrations that give you a complete, yet concise, overview of essential anatomy. The book’s user-friendly presentation consists of text on the left-hand page and beautiful full-color illustrations on the right-hand page. In this way, you get a “big picture” of anatomy principles, delivered one concept at a time -- making them easier to understand and retain. Striking the perfect balance between illustrations and text, Gross Anatomy: The Big Picture features: High-yield review questions and answers at the end of each chapter Numerous summary tables and figures that encapsulate important information 450 labeled and explained full-color illustrations A final exam featuring 100 Q&As Important clinically-relevant concepts called to your attention by convenient icons Bullets and numbering that break complex concepts down to easy-to-remember points

hand surface anatomy dorsal: Foot and Ankle Sports Orthopaedics Victor Valderrabano, Mark Easley, 2017-02-08 This book provides a comprehensive review of the diagnosis, management and treatment of sports injuries to the foot and ankle. The editors have assembled a list of contributors at the top of their field to define the medical management, treatment and surgery for the most common and highly debilitating sports injuries. Currently, foot and ankle injuries are the most common musculoskeletal injuries, thus this book fills the clear need for a state-of-the art resource that focuses upon this growing area of orthopaedic practice. Foot and Ankle Sports Orthopaedics is highly relevant to orthopaedic surgeons, sports orthopaedic surgeons and medical professionals dealing with sports injuries around the F&A. With clear and didactic information and superb illustrations, this book will prove to be an indispensable learning tool for readers seeking expert guidance to further their surgical skills in this area.

hand surface anatomy dorsal: **Pocket Tutor Surface Anatomy** Richard Tunstall, S Ali Mirjalili, 2019-10-31 Titles in the Pocket Tutor series give practical guidance at a highly-affordable price on subjects that medical students, foundation doctors and a range of other practitioners need help with ‘on the go’. The highly-structured, bite-size content helps novices combat the fear factor associated with day-to-day clinical training, and provides a handy reference that students and junior doctors can carry with them at all times. Pocket Tutor Surface Anatomy is an indispensable guide to a subject that is increasingly important on today’s medical courses and a crucial preamble to the

study of clinical skills and procedures, indeed to the study of all medicine and surgery. Key Features: Logical, sequential content: introduction to the principles of living anatomy, then chapters devoted to individual regions, with each sub-region illustrated by specially commissioned photographs featuring ghosted underlying structures Each region (e.g. Upper Limb) described in a consistent manner: Introduction & Core Features which focuses on Arteries & Veins, Nerves & Dermatomes and Core Landmarks; then for each subregion (e.g. Shoulder & Arm) Bones Joints & Ligaments, Muscles Tendons & Regions, and Neurovascular & Lymph Changes to second edition: New chapter on paediatric surface anatomy highlights the anatomical differences in children and how they vary during development 15+ new and improved radiological images match surface markings to underlying structures More sites of nerve injury, surgical incision lines and normal/pathological variation added to surface anatomy photos correlate anatomical landmarks to clinical practice Chapters reordered from head to toe to provide a more logical and accessible ordering of content Previous edition (9781907816178) published 2012.

hand surface anatomy dorsal: Outpatient Regenerative Medicine Mario Goisis, 2019-06-05 This book is unique in focusing expressly on regenerative medicine in the aesthetic field. With the aid of more than 400 color pictures, it provides step-by-step descriptions of procedures that can be performed easily in the private practice. The number of people pursuing anti-aging and cosmetic procedures in order to achieve a youthful, healthy, or simply improved aspect is continually increasing. At the same time the available techniques and materials have undergone rapid innovation in terms of both safety and quality. The practitioner no longer looks just at the correction or camouflage of an unwanted feature but rather also aims to address the aging process itself. Regenerative medicine appears to provide a unique and unlimited opportunity in this context. Autologous fat grafting, adipose-derived stem cells, and autologous platelet-rich plasma represent just some of the attractive options that can be used for volume restoration and facial rejuvenation.

hand surface anatomy dorsal: Handbook of Upper Extremity Examination Roger Pillemer, 2021-11-20 In addition to complementary radiographic imaging, the physical exam is an essential diagnostic element for the orthopedic surgeon. As such, learning to perform this exam thoroughly is of utmost importance to medical students, residents and interns on an orthopedic rotation and in later practice. This practical text succinctly presents all of the necessary information regarding the physical examination of the upper extremity. The hand, wrist, elbow and shoulder are discussed in dedicated thematic sections, with each section comprised of three main chapters. The initial chapter describes the musculoskeletal anatomy and function of the joint, presenting the tests themselves along with the rationale for performing them. The second chapter presents the systematic examinations carried out in every case, and the third chapter describes examinations for specific conditions relating to the joint, including tendinopathies, osteoarthritis, neurological conditions, deformities, and more. Plentiful bullet points and color images throughout the text describe and illustrate each test and physical sign. Convenient and user-friendly, Handbook of Upper Extremity Examination is a valuable, portable guide to this all-important diagnostic tool for students and practitioners alike.

hand surface anatomy dorsal: Atlas of Living & Surface Anatomy for Sports Medicine with DVD E-Book Philip F. Harris, Craig Ranson, 2016-07-02 This title is a comprehensive, highly illustrated atlas of human living and surface anatomy for effective physical examination of sports injuries. It covers normal surface and living human anatomy on a regional basis in sufficient depth to facilitate effective physical examination and manipulative techniques. Full colour photographs of anatomy and skeletal parts show how to locate and identify structures. - Detailed methodology on how to locate structures, how to palpate them, how to test muscle actions and joint movements and how to detect derangements. - The inclusion of photographs of relevant bony structures and dissections of specific parts of the body to assist in identifying features in the living subject is a unique feature. - Problem-solving case studies employing knowledge of living anatomy. - Full colour throughout.

hand surface anatomy dorsal: Injections in Aesthetic Medicine Mario Goisis, 2013-12-17 The

use of injectables, known as dermal fillers, is becoming ever more popular in aesthetic medicine. Full-face and full-body treatments using such fillers are increasingly substituting for various surgical techniques; not only do they provide immediate results at a lower cost, but they also avoid the use of general anesthesia and shorten the recovery period. In addition, dermal fillers can be successfully used for body remodeling, for example in patients with bow legs and those requiring breast remodeling. This book outlines the fundamental principles of the use of different fillers and injection techniques in the treatment of facial and body areas. An impressive collection of sequential color photographs illustrate the procedures step by step and demonstrate the results. The volume will be an invaluable tool for aesthetic doctors, practicing dermatologists, plastic surgeons, and all other physicians interested in the field of aesthetic medicine.

hand surface anatomy dorsal: Color Atlas of Anatomy Johannes Wilhelm Rohen, Chihiro Yokochi, Elke Lütjen-Drecoll, 2006 This atlas includes full-color photographs of actual cadaver dissections instead of idealized illustrations, to accurately and realistically represent anatomical structures. Often used by students as an alternative or supplement to their lab experience, and as an introduction to exactly what they should see before they dissect, as well as a study aid before practical/identification exams.

hand surface anatomy dorsal: Atlas of Surgical Anatomy of the Hand Eduardo Zancolli, Elbio P. Cozzi, 1992 An atlas of hand and wrist dissections which covers tendons, joints, nerves, muscles and vascular systems. Illustrated with full-colour photographs of dissections and detailed drawings of micro-anatomy, this text should be of interest to hand surgeons, plastic surgeons and orthopaedic surgeons.

hand surface anatomy dorsal: Musculoskeletal Imaging Volume 2 Mihra S. Taljanovic, Imran M. Omar, Kevin B. Hoover, Tyson S. Chadaz, 2019 Musculoskeletal Imaging Volume 2 summarizes the key information related to metabolic, infectious and congenital diseases; internal derangement of the joints; and arthrography and ultrasound. Succinct, structured overviews of each pathology are ideal for use by radiology residents during their musculoskeletal rotations and for residents, fellows, and practicing radiologists for board exam preparation or for daily clinical reference.

hand surface anatomy dorsal: Human Anatomy Leslie Klenerman, 2015 An understanding of the structure and function of the human body is vital for anyone studying the medical and health sciences. In this book, Leslie Klenerman provides a clear and accessible overview of the main systems of the human anatomy, illustrated with a number of clear explanatory diagrams.

hand surface anatomy dorsal: Gray's Atlas of Anatomy Richard Lee Drake, 2008-01-01 Gray's Atlas of Anatomy, the companion resource to the popular Gray's Anatomy for Students, presents a vivid, visual depiction of anatomical structures. Newly updated with a wealth of material to facilitate study, this medical textbook demonstrates the correlation of structures with appropriate clinical images and surface anatomy - essential for proper identification in the dissection lab and successful preparation for course exams. Clinically focused, consistently and clearly illustrated throughout, and logically organized, Gray's Atlas of Anatomy makes it easier than ever to master the essential anatomy knowledge you need! Build on your existing anatomy knowledge with structures presented from a superficial to deep orientation, representing a logical progression through the body. Identify the various anatomical structures of the body and better understand their relationships to each other with the visual guidance of nearly 1,000 exquisitely illustrated anatomical figures. Visualize the clinical correlation between anatomical structures and surface landmarks with surface anatomy photographs overlaid with anatomical drawings. Recognize anatomical structures as they present in practice through more than 270 clinical images - including laparoscopic, radiologic, surgical, ophthalmoscopic, otoscopic, and other clinical views - placed adjacent to anatomic artwork for side-by-side comparison. Quickly access and review key information with more clinical correlations, in addition to new Summary Tables at the end of each chapter that cover relevant muscles, nerves, and arteries. Gain a full understanding of cranial nerves through a brand-new Cranial Nerve Review section that offers a visual guide of the nerves, a table of

reflexes, and an additional table of nerve lesions. Access the complete contents, dissection video clips, and self-assessment questions online at Student Consult.com.

hand surface anatomy dorsal: Atlas of Clinical Gross Anatomy Kenneth P. Moses, Pedro B. Nava, John C. Banks, Darrell K. Petersen, 2012-05-07 Atlas of Clinical Gross Anatomy uses over 500 incredibly well-executed and superb dissection photos and illustrations to guide you through all the key structures you'll need to learn in your gross anatomy course. This medical textbook helps you master essential surface, gross, and radiologic anatomy concepts through high-quality photos, digital enhancements, and concise text introductions throughout. Get a clear understanding of surface, gross, and radiologic anatomy with a resource that's great for use before, during, and after lab work, in preparation for examinations, and later on as a primer for clinical work. Learn as intuitively as possible with large, full-page photos for effortless comprehension. No more confusion and peering at small, closely cropped pictures! Easily distinguish highlighted structures from the background in each dissection with the aid of digitally color-enhanced images. See structures the way they present in the anatomy lab with specially commissioned dissections, all done using freshly dissected cadavers prepared using low-alcohol fixative. Bridge the gap between gross anatomy and clinical practice with clinical correlations throughout. Master anatomy efficiently with one text covering all you need to know, from surface to radiologic anatomy, that's ideal for shortened anatomy courses. Review key structures quickly thanks to detailed dissection headings and unique icon navigation. Access the full text and self assessment questions at studentconsult.com.

hand surface anatomy dorsal: Grant's Atlas of Anatomy A. M. R. Agur, Arthur F. Dalley, 2009 Renowned for its accuracy, pedagogy, and clinical relevance, this classic anatomy atlas is updated and features such improvements as updated artwork, more vital tissues colors, new conceptual diagrams, vibrantly re-colored illustrations, and a more consistent art style.

hand surface anatomy dorsal: The Ulnar Nerve Giuliano Gentili, Mario Di Napoli, 2016-11-25 This book systematically reviews sensory and motor nerve conduction studies on the ulnar nerve, from pilot human studies of peripheral nerve conduction in the 1950s through to the most recent scientific evidence. Precise descriptions are provided of approx. 70 nerve conduction techniques that were reproduced in the laboratory, with organization of the techniques according to practical criteria for ease of reference. Particular attention is devoted to those techniques that have shown higher sensitivity and specificity in diagnosis of compressive mononeuropathies, such as ulnar neuropathy at the elbow or wrist. Normal and pathological values derived from the original articles and the subsequent literature are presented, and the wealth of illustrative material facilitates comprehension and reproduction of each technique. The volume is completed by a detailed, well-illustrated glossary explaining the more commonly used terms in electrodiagnostic medicine. This book will appeal to novice and experienced neurologists, students, clinical neurophysiology technicians, and rehabilitation physicians. It represents a logical extension of the volumes on the median nerve recently published by Springer.

hand surface anatomy dorsal: Hand Trauma in Clinical Practice Prateush Singh, 2019-04-02 This book comprehensively covers hand trauma from initial presentation to management. Material is presented in an easy to follow practically applicable way, bridging the gap between what trainees encounter during training and what is encountered in a busy emergency department . Topics covered include upper limb anatomy, soft tissue injuries and infections, hand fractures, anaesthesia, and referrals from primary care, with detailed guides provided on how to successfully perform techniques such as digit replantation, extravasation, and locoregional flaps. Hand Trauma in Clinical Practice systematically describes a variety of categories of hand trauma, and plastic and orthopaedic surgical techniques. Therefore, it represents a valuable resource for practising and trainee plastic surgeons, orthopaedic surgeons, and emergency care specialists.

hand surface anatomy dorsal: Anatomy in Surgery Philip Thorek, 2012-12-06 In this book on surgical anatomy, the author ter of the illustrations are in color-a feature has deviated considerably from the usual plan which adds greatly to their value. and has presented the material with a stronger Anatomy is an important phase of surgery surgical viewpoint. Obviously, it will appeal and

is very necessary in the training of a surgeon primarily to surgeons and particularly to those geon. Years ago it was perhaps overempha in training because operative technic is in sized in the prerequisites of a surgeon. During cluded with the anatomy. The entire body is recent years when a knowledge of physiology covered in the anatomic discussion and the was found to be so important to the surgeon, principles of technic described for the impor anatomy has to a great extent been neglected. tant operations. This method of presentation The pendulum is threatening to swing too far of anatomic data has an obvious advantage and give the young surgeon the idea that he in that it correlates the anatomy with the tech need not spend time on anatomy. The time nical phase of surgery; without question, the will never come when anatomy will be unim young surgeon will find that this integration portant to the surgeon; the young surgeon will make it much easier for him to remember must always appreciate this. It may be safe the important anatomic details.

hand surface anatomy dorsal: Clemente's Anatomy Dissector Carmine D. Clemente, 2010 A comprehensive manual of anatomical dissection, this title provides in-depth and detailed explanations for each dissection, enabling students to self-teach. It correlates surface anatomy to anatomical structures revealed in the dissections, which is important for clinical correlation.

hand surface anatomy dorsal: Instant Anatomy Robert H. Whitaker, Neil R. Borley, 2016-02-22 Instant Anatomy presents anatomy and anatomical relationships in a simple, unique, schematic manner to aid the speedy understanding and retrieval of anatomical facts. It shows structures such as nerves and blood vessels in their entirety, unlike the partial, regional presentations given in most textbooks. Covering the major aspects of anatomy, each section presents the relevant structures in double page spreads, with clear, full-colour diagrams on the left and concise text for each structure on the right. This new fifth edition includes more surface anatomy such as new myotome maps, bones of the hands and feet, principles of movement at shoulder and hip and images to clarify the understanding of the inguinal region and the lesser sac of the stomach. Ideal for use alongside a core anatomy textbook, Instant Anatomy is the perfect quick reference guide for medical students, surgeons, radiologists and those in many other specialties. The companion website at www.instantanatomy.net with its podcasts and wide ranging multiple choice questions provide invaluable exam preparation.

hand surface anatomy dorsal: Anatomy, Descriptive and Surgical Henry Gray, 1880

hand surface anatomy dorsal: Manual of Nerve Conduction Study and Surface Anatomy for Needle Electromyography Hang J. Lee, Joel A. DeLisa, 2005 This manual is a practical, illustrated how-to guide to the proper techniques and electrode placements for common nerve conduction studies. The first section describes each nerve conduction study, including placement of electrodes, typical electromyography equipment settings, normal values, and pearls and pitfalls. The second section provides detailed coverage of surface anatomy for needle electromyography and shows where to place the needles for each muscle. More than 200 clear photographs demonstrate correct placement of needle electrodes. Chapters in each section follow a consistent sequence and are written in outline format to help readers find information quickly.

hand surface anatomy dorsal: Mammalian Anatomy Horace Jayne, 1898

hand surface anatomy dorsal: Human Anatomy Sujatha Kiran, 2011-12 This manual is a comprehensive guide to the dissection of different parts of the human anatomy. Beginning with an introduction to anatomical terminology, the book navigates step by step through different parts of the anatomy - upper limbs, thorax, abdomen, pelvis, lower limb, head and neck, and central nervous system. More than 400 illustrations depict every dissection.

hand surface anatomy dorsal: Gray's Anatomy E-Book , 2015-09-25 In 1858, Drs. Henry Gray and Henry Vandyke Carter created a book for their surgical colleagues that established an enduring standard among anatomical texts. After more than 150 years of continuous publication, Gray's Anatomy remains the definitive, comprehensive reference on the subject, offering ready access to the information you need to ensure safe, effective practice. This 41st edition has been meticulously revised and updated throughout, reflecting the very latest understanding of clinical anatomy from field leaders around the world. The book's traditional lavish art programme and clear text have been

further honed and enhanced, while major advances in imaging techniques and the new insights they bring are fully captured in new state-of-the-art X-ray, CT, MR, and ultrasonic images. - Presents the most detailed and dependable coverage of anatomy available anywhere. - Regional organization collects all relevant material on each body area together in one place, making access to core information easier for clinical readers. - Anatomical information is matched with key clinical information where relevant. - Numerous clinical discussions emphasize considerations that may affect medical care. - Each chapter has been edited by experts in their field, ensuring access to the very latest evidence-based information on that topic. - More than 1,000 completely new photographs, including an extensive electronic collection of the latest X-ray, CT, MR, and histological images. - The downloadable Expert Consult eBook version included with your purchase allows you to search all of the text, figures, references and videos from the book on a variety of devices. - Carefully selected electronic enhancements include additional text, tables, illustrations, labelled imaging and videos – as well as 24 specially invited 'Commentaries' on new and emerging topics related to anatomy.

hand surface anatomy dorsal: Sports Injuries Mahmut Nedim Doral, Jon Karlsson, 2015-06-29 *Sports Injuries: Prevention, Diagnosis, Treatment and Rehabilitation* covers the whole field of sports injuries and is an up-to-date guide for the diagnosis and treatment of the full range of sports injuries. The work pays detailed attention to biomechanics and injury prevention, examines the emerging treatment role of current strategies and evaluates sports injuries of each part of musculoskeletal system. In addition, pediatric sports injuries, extreme sports injuries, the role of physiotherapy, and future developments are extensively discussed. All those who are involved in the care of patients with sports injuries will find this textbook to be an invaluable, comprehensive, and up-to-date reference.

hand surface anatomy dorsal: Human Hand Function Lynette A. Jones, Susan J. Lederman, 2006-04-20 Surveying normal hand function in health individuals, this book presents a conceptual framework for analysing what is known about it. It organises human-hand research on a continuum that ranges from activities that are sensory to those with a strong motor component. It is useful for researchers in neuroscience, cognitive science, and gerontology.

hand surface anatomy dorsal: Gray's Basic Anatomy Richard Drake, Richard Lee Drake, Wayne Vogl, Adam W. M. Mitchell, 2012-01-01 Equipping you with all the essential anatomy information you need to know, this new medical textbook lets you study efficiently while being confident in your mastery of the most important anatomical concepts.

hand surface anatomy dorsal: Mammalian Anatomy; a Preparation for Human and Comparative Anatomy Horace Jayne, 1898

hand surface anatomy dorsal: Handbook of Fingerprint Recognition Davide Maltoni, Dario Maio, Anil K. Jain, Salil Prabhakar, 2006-04-06 A major new professional reference work on fingerprint security systems and technology from leading international researchers in the field. Handbook provides authoritative and comprehensive coverage of all major topics, concepts, and methods for fingerprint security systems. This unique reference work is an absolutely essential resource for all biometric security professionals, researchers, and systems administrators.

hand surface anatomy dorsal: Anatomy & Physiology Lindsay Biga, Devon Quick, Sierra Dawson, Amy Harwell, Robin Hopkins, Joel Kaufmann, Mike LeMaster, Philip Matern, Katie Morrison-Graham, Jon Runyeon, 2019-09-26 A version of the OpenStax text

hand surface anatomy dorsal: Updates in Percutaneous Coronary Intervention, An Issue of Interventional Cardiology Clinics Matthew J. Price, 2019-04-28 This issue of *Interventional Cardiology Clinics* will explore Updates in Percutaneous Coronary Intervention. Curated by the series Editor-in-Chief, Dr. Matthew J. Price, this issue will cover topics and advances in the field that are relevant for practicing clinicians. This issue is one of four selected each year by Dr. Price. The volume will include articles on: Current Concepts in Intraprocedural Pharmacology During PCI; Periprocedural Myocardial Infarction in Contemporary Practice; Newer Generation Metallic Stents: Design, Performance Characteristics, and Outcomes; Distal Transradial Access for Coronary

Angiography and Intervention; Clinical Outcomes Data for iFR-guided PCI; Culprit-only or Complete Revascularization During STEMI in Patients with and Without Shock; Technical Approaches to Left Main Coronary Intervention: Contemporary Best Practices; Robotic Assisted Percutaneous Coronary Intervention; Orbital Atherectomy: A Comprehensive Review; and Percutaneous revascularization of spontaneous coronary artery dissection, among others.

Hand - Wikipedia

A hand is a prehensile, multi- fingered appendage located at the end of the forearm or forelimb of primates such as humans, chimpanzees, monkeys, and lemurs. A few other vertebrates such as ...

Hand | Definition, Anatomy, Bones, Diagram, & Facts | Britannica

Jul 19, 2025 · hand, grasping organ at the end of the forelimb of certain vertebrates that exhibits great mobility and flexibility in the digits and in the whole organ. It is made up of the wrist joint, ...

Complete Guide to Hand Anatomy: Parts, Names & Diagram

Mar 9, 2024 · Learn the hand anatomy & its functions with our comprehensive guide. Discover the different parts of a hand and how they work together.

Skuld | Piggy Wiki | Fandom

Skuld is an extra skin in Piggy, obtainable from Season 8 - The Decaying, and a secondary antagonist who appears in the second chase of the Decay II: Delirium character-focused chapter. ...

Anatomy of the Hand - Johns Hopkins Medicine

Anatomy of the Hand The hand is composed of many different bones, muscles, and ligaments that allow for a large amount of movement and dexterity. There are three major types of bones in the ...

Hand Bones - Names & Structure with Labeled Diagrams

Hand Bones There are 27 bones in each human hand, with the total number being 54. These bones, along with the muscles and ligaments in the region, give structure to the human hand and allow ...

Hand - Wikipedia

A hand is a prehensile, multi- fingered appendage located at the end of the forearm or forelimb of primates such as humans, chimpanzees, monkeys, and lemurs. A few other vertebrates such ...

Hand | Definition, Anatomy, Bones, Diagram, & Facts | Britannica

Jul 19, 2025 · hand, grasping organ at the end of the forelimb of certain vertebrates that exhibits great mobility and flexibility in the digits and in the whole organ. It is made up of the wrist joint, ...

Complete Guide to Hand Anatomy: Parts, Names & Diagram

Mar 9, 2024 · Learn the hand anatomy & its functions with our comprehensive guide. Discover the different parts of a hand and how they work together.

Skuld | Piggy Wiki | Fandom

Skuld is an extra skin in Piggy, obtainable from Season 8 - The Decaying, and a secondary antagonist who appears in the second chase of the Decay II: Delirium character-focused ...

Anatomy of the Hand - Johns Hopkins Medicine

Anatomy of the Hand The hand is composed of many different bones, muscles, and ligaments that allow for a large amount of movement and dexterity. There are three major types of bones ...

Hand Bones - Names & Structure with Labeled Diagrams

Hand Bones There are 27 bones in each human hand, with the total number being 54. These bones, along with the muscles and ligaments in the region, give structure to the human hand ...

[Back to Home](#)