Male Pelvic Anatomy Front View



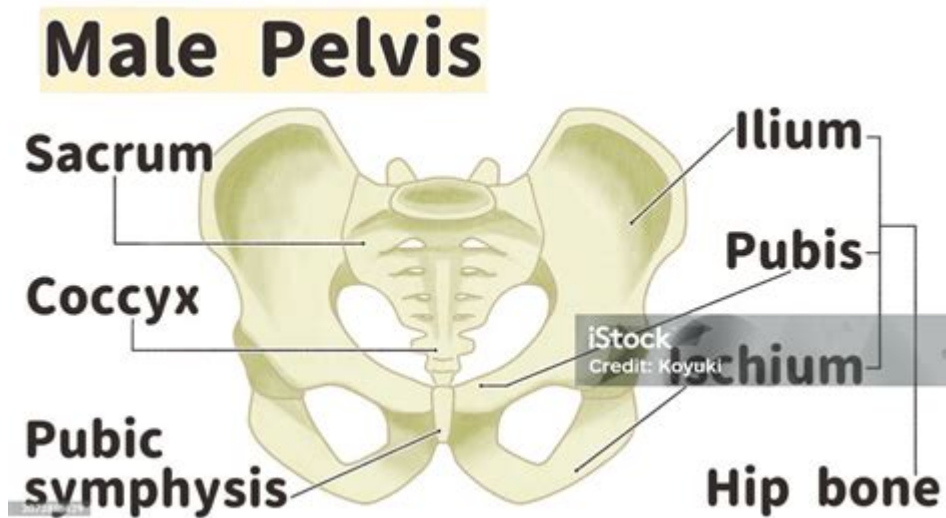

Male Pelvic Anatomy Front View: A Comprehensive Guide

Understanding the male pelvic anatomy is crucial for anyone interested in human biology, medicine, fitness, or even artistic representation of the human form. This comprehensive guide provides a detailed look at the male pelvis from a front view perspective, exploring its key components, their functions, and common variations. We'll delve into the bones, muscles, and organs visible in an anterior view, making complex anatomical information accessible and engaging.

The Bony Structure: A Foundation of Support

The male pelvis, viewed from the front, presents a robust structure primarily composed of three paired bones: the ilium, ischium, and pubis. These bones fuse together during adolescence to form the acetabulum, a deep socket that articulates with the head of the femur (thigh bone), forming the hip joint.

Ilium: The Superior Wing

The ilium forms the largest and uppermost portion of the hip bone. Its flared, wing-like structure contributes significantly to the overall width of the pelvis. From a front view, you primarily see the anterior superior iliac spine (ASIS), a palpable bony landmark often used in anatomical measurements and procedures.

Ischium: The Supporting Base

The ischium contributes to the lower and posterior aspects of the pelvis. While much of the ischium is hidden from a front view, the ischial tuberosity (sit bone) plays a crucial role in weight bearing when seated. Its proximity to the pubic bone contributes to the overall stability of the pelvic girdle.

Pubis: The Anterior Connection

The pubis forms the anterior portion of the hip bone and connects the two halves of the pelvis at the pubic symphysis. This cartilaginous joint allows for slight movement, especially during childbirth in females, although the movement is considerably less pronounced in males. The pubic symphysis is clearly visible in a front view.

Muscles of the Anterior Pelvis: Movement and Stability

The anterior pelvic region is a complex interplay of muscles responsible for movement of the hip, thigh, and trunk.

Rectus Abdominis:

The "six-pack" muscles, the rectus abdominis, originate from the pubic crest and extend vertically up the abdomen. They're crucial for flexion of the trunk (bending forward). While primarily abdominal muscles, their attachment to the pubis makes them integral to pelvic stability and movement.

External Oblique:

These muscles lie laterally on the abdomen and contribute to trunk rotation, lateral flexion, and also aid in forced expiration. Their attachment points near the pubic tubercle contribute to pelvic support and movement.

Adductor Muscles:

Located on the inner thigh, the adductor muscles (adductor longus, brevis, and magnus) are responsible for adduction of the thigh (bringing the leg toward the midline). Their origin points on the pubis and ischium are critical to their function.

Organs Visible (Partially) in a Front View:

While many pelvic organs are situated deeper and not directly visible in a front view, some aspects can be inferred or partially observed.

Bladder:

The bladder, a hollow organ storing urine, rests inferior to the pubic symphysis. Its distension (filling) can be palpable above the pubic bone.

Prostate Gland (Partially):

The prostate gland, crucial for male reproductive function, lies just inferior to the bladder. A portion may be palpable through rectal examination but is not directly visible in a front view.

Clinical Significance and Variations:

Understanding the male pelvic anatomy is vital in several medical fields, including urology, orthopedics, and obstetrics and gynecology (though less so for the purely male aspect). Conditions affecting the pelvis, such as hernias, fractures, or prostate issues, require a thorough understanding of this anatomical region. Variations in pelvic shape and size exist, influencing individual movement and susceptibility to certain injuries.

Conclusion:

The male pelvic anatomy, viewed from the front, reveals a complex interplay of bone, muscle, and organ systems. This structure supports the body's weight, enables movement, and houses vital organs. Understanding this intricate anatomy provides a foundation for appreciating human physiology and for comprehending various health conditions and treatments. This comprehensive guide has aimed to provide a clear and accessible overview of this important anatomical region.

FAQs:

1. What is the difference between the male and female pelvis in a front view? The female pelvis is generally wider and shallower than the male pelvis, reflecting its role in childbirth. The pubic arch is also wider in females.
2. What are some common injuries to the male pelvis? Common injuries include fractures of the pubic rami, acetabulum fractures, and pelvic avulsions (tears of muscle attachments from the bone).
3. How can I visualize the male pelvis in a front view without anatomical models? Try using online 3D anatomical models or referring to detailed anatomical atlases.
4. Are there any imaging techniques that can visualize the male pelvis effectively? X-rays, CT scans, and MRI scans can provide detailed images of the bony structures and soft tissues of the male pelvis.
5. What is the role of the pelvic floor muscles in men? Pelvic floor muscles support pelvic organs, aid in urination and defecation, and contribute to sexual function. Weakness in these muscles can lead to various issues.

male pelvic anatomy front view: Out in the Open R. Louis Schultz, 1999 This is everything you ever wanted to know about the pelvis but were afraid to ask. Louis Schultz examines the male pelvis under the dual lens of culture and science. North American culture prizes male strength, upper-body bulk, and muscularity, but ignores male genitalia for anything other than sexual function. The author strives to increase knowledge of this body region with a guide to male pelvic anatomy and a

discussion of male sexual pleasure and emotions.

male pelvic anatomy front view: Anatomy and Physiology J. Gordon Betts, Peter DeSaix, Jody E. Johnson, Oksana Korol, Dean H. Kruse, Brandon Poe, James A. Wise, Mark Womble, Kelly A. Young, 2013-04-25

male pelvic anatomy front view: Applied Anatomy of the Pelvis Werner Lierse, 2012-12-06
The foundation needed for the understanding and hence the treatment of a disease is a knowledge of the natural morphology and physiology of the affected organ and the system to which it belongs. In describing the anatomy of the pelvis and its organs in relation to medical practice, attention will be paid to defensive, reproductive, metabolic and excretory systems as well as to describing physical features and surgical approaches. The disposition of the pelvic organs in the body framework merits particular attention. The pelvis and its organs undergo considerable sexual differentiation, the functions of those with opening and closing mechanisms require training, and the pelvis is the keystone of the lower limbs and the spine. Disorders of pelvic organs cause distressing illnesses. Deliberate limitation of the scope of this volume excludes description of the anatomic foundations of pregnancy, childbirth and the puerperium. These will be dealt with in a separate volume. Not only are the anatomic foundations of medical practice the starting point of the account, they are also constantly kept in view. The illustrations and text combine to provide a visual synopsis. The illustrations are based on original dissections and are drawn true to scale as far as possible. No use has been made of special means of visualizing organs or their vasculature, such as roentgenography, computed tomography, arteriography, phlebography, lymphography and sonography. Technical standards change rapidly and individual findings inevitably receive overmuch attention. Relevant publications are named in the list of references.

male pelvic anatomy front view: Atlas of Vascular Anatomy Renan Uflacker, 2007 This atlas details the vascular anatomy seen on angiographic images and in the new imaging modalities. The book presents the complete anatomy of the arteries, veins, and lymphatic system by body region. Full-color drawings are correlated with angiographic images to guide evaluation and management of vascular disease and performance of endovascular procedures. For this Second Edition, Dr. Uflacker has added more than 100 pictures and extensively reviewed the anatomical description of the vascular system. He has expanded the cardiac chapter with new CTA and MRI images, added percutaneous access where needed, and expanded the coverage of lower extremity anatomy.

male pelvic anatomy front view: Anatomy & Physiology Lindsay Biga, Devon Quick, Sierra Dawson, Amy Harwell, Robin Hopkins, Joel Kaufmann, Mike LeMaster, Philip Matern, Katie Morrison-Graham, Jon Runyeon, 2019-09-26 A version of the OpenStax text

male pelvic anatomy front view: Pelvic Ring Fractures Axel Gänsslen, Jan Lindahl, Stephan Grechenig, Bernd Füchtmeier, 2020-11-25 This book provides in-depth coverage of all aspects of pelvic ring fractures and their management. The opening chapters supply essential information on surgical anatomy, biomechanics, classification, clinical evaluation, radiological diagnostics, and emergency and acute management. The various operative techniques, including navigation techniques, that have been established and standardized over the past two decades are then presented in a step-by-step approach. Readers will find guidance on surgical indications, choice of approaches, reduction and fixation strategies, complication management, and optimization of long-term results. Specific treatment concepts are described for age-specific fractures, including pediatric and geriatric injuries, and secondary reconstructions. Pelvic ring fractures represent challenging injuries, especially when they present with concomitant hemodynamic instability. This book will help trauma and orthopaedic surgeons at all levels of experience to achieve the primary treatment aim of anatomic restoration of the bony pelvis to preserve biomechanical stability and avoid malunion with resulting clinical impairments.

male pelvic anatomy front view: MRI of the Female and Male Pelvis Riccardo Manfredi, Roberto Pozzi Mucelli, 2014-11-28 Based on the experience of two Italian referral centers, the book depicts the characteristic findings obtained when using MR imaging to study the male and female pelvis including the obstetric applications. Each chapter provides a comprehensive account of the

use of the imaging technique of examination, including the most recent advances in MR imaging, the anatomy and MR possibilities in the identification, characterization and staging of the different pelvic diseases highlighting its diagnostic possibilities. The advances in fetal MRI, representing the cutting edge of pelvic MR imaging, will also be depicted. The text is complemented by numerous illustrations, as well as clinical cases that make this a very practice-oriented work, presenting the role of diagnostic imaging in every-day clinical activity. The volume will prove an invaluable guide for both residents and professionals with core interest in gynecology, obstetrics and urology.

male pelvic anatomy front view: *Musculoskeletal Diseases 2021-2024* Juerg Hodler, Rahel A. Kubik-Huch, Gustav K. von Schulthess, 2021 This open access book focuses on imaging of the musculoskeletal diseases. Over the last few years, there have been considerable advances in this area, driven by clinical as well as technological developments. The authors are all internationally renowned experts in their field. They are also excellent teachers, and provide didactically outstanding chapters. The book is disease-oriented and covers all relevant imaging modalities, with particular emphasis on magnetic resonance imaging. Important aspects of pediatric imaging are also included. IDKD books are completely re-written every four years. As a result, they offer a comprehensive review of the state of the art in imaging. The book is clearly structured with learning objectives, abstracts, subheadings, tables and take-home points, supported by design elements to help readers easily navigate through the text. As an IDKD book, it is particularly valuable for general radiologists, radiology residents, and interventional radiologists who want to update their diagnostic knowledge, and for clinicians interested in imaging as it relates to their specialty.

male pelvic anatomy front view: Part 1 MRCOG Revision Notes and Sample SBAs Neelanjana Mukhopadhaya, Jyotsna Pundir, Mala Arora, 2020-12-10 This concise yet comprehensive guide is focused on the curriculum and current exam style of the MRCOG Part 1 examination. It integrates clinical knowledge with basic science, providing readers with a deeper understanding of pathophysiology of medical disorders in obstetrics and gynaecology. The lead editor is a member of the Part 1 Examination Committee and her insights are skilfully woven into the book's revision notes, sample Single Best Answer (SBA) question and answer explanations, and tips on exam technique. The book encourages a structured thought process to develop, making it easier for clinicians to make differential diagnoses and conduct relevant investigations and treatment plans. The focus on basic sciences also endows readers with the ability to develop research ideas and evaluate findings. Featuring easy-to-read text, highlighted key points, illustrations, and plenty of practice papers, this succinct guide is essential preparation reading for trainee obstetricians and gynaecologists taking the challenging Part 1 MRCOG exam.

male pelvic anatomy front view: Gross Anatomy: The Big Picture, Second Edition. SMARTBOOK™ David A. Morton, K. Bo Foreman, Kurt H. Albertine, 2011-06-14 Get the BIG PICTURE of Gross Anatomy in the context of healthcare – and zero-in on what you really need to know to ace the course and board exams! Gross Anatomy: The Big Picture is the perfect bridge between review and textbooks. With an emphasis on what you truly need to know versus “what’s nice to know,” it features 450 full-color illustrations that give you a complete, yet concise, overview of essential anatomy. The book’s user-friendly presentation consists of text on the left-hand page and beautiful full-color illustrations on the right-hand page. In this way, you get a “big picture” of anatomy principles, delivered one concept at a time -- making them easier to understand and retain. Striking the perfect balance between illustrations and text, Gross Anatomy: The Big Picture features: High-yield review questions and answers at the end of each chapter Numerous summary tables and figures that encapsulate important information 450 labeled and explained full-color illustrations A final exam featuring 100 Q&As Important clinically-relevant concepts called to your attention by convenient icons Bullets and numbering that break complex concepts down to easy-to-remember points

male pelvic anatomy front view: *Prostate Ultrasound* Christopher R. Porter, Erika M. Wolff, 2014-11-29 Prostate Ultrasound: Current Practice and Future Directions addresses the most up-to-date imaging techniques that incorporate ultrasound in the evaluation of prostate cancer. The

volume features an important section on the applied physics of ultrasound and the future techniques that promise soon be to be routinely available as we continue to improve our ability to evaluate this optically illusive disease. The volume evaluates imaging of the prostate for the diagnosis and treatment of these benign conditions, and evaluates the future of pelvic floor ultrasound in the male. The general scope encompasses the physics of ultrasound, the technical aspects on the use of ultrasound, and the actual present day state of the art use of ultrasound in the treatment and diagnosis of men with prostatic issue. The volume also includes the unique feature of providing links to video clips that illustrate techniques of diagnostic ultrasound that will provide the reader with the foundation to perform accurate and safe ultrasound exams. Prostate Ultrasound: Current Practice and Future Directions will be of great value to urologists, radiologists, medical oncologists ultrasound technicians and fellows and residents in urology.

male pelvic anatomy front view: Vaginal Pessaries Teresa Tam, Matthew F. Davies, 2019-11-07 With mesh surgery for prolapse sometimes proving problematic, there has been a resurgence of professional medical interest in more traditional methods for the management of prolapse and of stress urinary incontinence. This concise guide to the practical aspects of pessary use will be of interest to all gynecologists involved in the clinical management of the patient with these problems. Contents: Historical review * Pessaries for pelvic organ prolapse * Incontinence pessaries * Pessary fitting * Pessary care * Outcomes of pessary use * Current clinical studies on vaginal pessaries Cover image of vaginal pessaries © 2019 Rick Hicaro, Jr., Chicago, IL 60647, USA

male pelvic anatomy front view: Male Pelvic Fitness Andrew L Siegel MD, 2014-06 MALE PELVIC FITNESS: OPTIMIZING SEXUAL & URINARY HEALTH unveils the largely unrecognized and little known powers of the mysterious male pelvic floor muscles and how to harness their potential. The pelvic floor muscles

male pelvic anatomy front view: The Evolutionary Biology of the Human Pelvis Cara M. Wall-Scheffler, Helen K. Kurki, Benjamin M. Auerbach, 2020-01-16 Synthesizes and re-examines the evolution of the human pelvis, which sits at the interface between locomotion and childbirth.

male pelvic anatomy front view: Evidence-Based Physical Therapy for the Pelvic Floor Kari Bø, Bary Berghmans, Siv Mørkved, Marijke Van Kampen, 2014-11-04 Bridging the gap between evidence-based research and clinical practice, Physical Therapy for the Pelvic Floor has become an invaluable resource to practitioners treating patients with disorders of the pelvic floor. The second edition is now presented in a full colour, hardback format, encompassing the wealth of new research in this area which has emerged in recent years. Kari Bø and her team focus on the evidence, from basic studies (theories or rationales for treatment) and RCTs (appraisal of effectiveness) to the implications of these for clinical practice, while also covering pelvic floor dysfunction in specific groups, including men, children, elite athletes, the elderly, pregnant women and those with neurological diseases. Crucially, recommendations on how to start, continue and progress treatment are also given with detailed treatment strategies around pelvic floor muscle training, biofeedback and electrical stimulation. aligns scientific research with clinical practice detailed treatment strategies innovative practice guidelines supported by a sound evidence base colour illustrations of pelvic floor anatomy and related neuroanatomy/ neurophysiology MRIs and ultrasounds showing normal and dysfunctional pelvic floor incorporates vital new research and material uses key summary boxes throughout new edition to highlight quick reference points now in full colour throughout and a hardback format

male pelvic anatomy front view: Pelvic Dysfunction in Men Grace Dorey, 2006-07-11 Following on from the first book entitled 'Conservative treatment of Male Urinary Incontinence and Erectile Dysfunction' this book has been expanded to include seven new chapters and existing chapters have been extensively updated. It is written primarily for those specialist continence physiotherapists who are unsure of the treatment for male patients with lower urinary tract symptoms. The classification of male urinary incontinence has been restructured in line with the International Continence Society standardisation of terminology. The subjective and objective physiotherapy assessment is covered chronologically, to enable the clinician to conduct a meaningful

investigation and arrive at a logical diagnosis.

male pelvic anatomy front view: *The Pelvic Floor* Beate Carriere, Cynthia Markel Feldt, 2011-01-01 The remarkably complex pelvic floor and its disorders comprise one of the most interesting -- and challenging -- areas of physical therapy. And recently, common problems once considered taboo, such as incontinence, have become mainstream issues. More than ever before, a solid understanding of the structure and function of the manifold problems of the pelvic floor is vital to successful treatment. This groundbreaking work brings together an international team of world-renowned experts in the treatment of urinary and fecal incontinence, as well as sexual dysfunction, to provide a comprehensive guide to the structure and function of the muscles of the pelvic floor. Using concise text and clear illustrations and helpful photographs, the authors present all phenomena associated with pelvic floor dysfunction. The authors begin with a detailed overview of the anatomy and physiology of the pelvic floor, and then discuss all state-of-the-art diagnostic and treatment strategies, from biofeedback and manual therapy to the causes of different types of pain and psychosocial problems. Detailed discussions of the specific issues associated with children, women, and men, as well as with rectal and anal dysfunction, follow. With its thorough coverage, this highly practical text is essential reading for all health care professionals who wish to provide their patients suffering from disorders of the pelvic floor with the best care available.

male pelvic anatomy front view: Upper Tract Urothelial Carcinoma Shahrokh F. Shariat, Evangelos Xylinas, 2014-09-13 Upper Tract Urothelial Carcinoma represents the first book of its kind to be dedicated solely to UTUC. Its aim is to improve understanding and eventually care of a disease that is greatly understudied and underappreciated, yet commonly dealt with by many medical and urologic oncologists. The volume features new data regarding genetic susceptibility, gene expression studies and causative factors; contemporary concepts and controversies regarding diagnosis and staging of UTUC; prediction tools and their value in treatment decisions within each disease stage and patient selection and treatment options such as endoscopic management, distal ureterectomy, radical nephroureterectomy and chemotherapy. Up-to-date information regarding boundaries of surgical resection, indication and extent of lymphadenectomy is covered as well as the role of perioperative/neoadjuvant chemotherapy in patients with high-risk UTUC. Upper Tract Urothelial Carcinoma will be of great value to all Urologists, Medical Oncologists and fellows in Urologic Oncology as well as upper level residents in training in Urology and Medical Oncology.

male pelvic anatomy front view: Clinical Anatomy: A Case Study Approach Mark Hankin, Dennis Morse, Carol Bennett-Clarke, 2013-05-30 A UNIQUE TEXT THAT BRIDGES THE GAP BETWEEN BASIC AND CLINICAL ANATOMY Filled with 50 cases that consider 130 possible diagnoses, and more than 250 illustrations, this concise, highly accessible book is a must for medical students and professionals preparing for their courses, boards, and practice. With each chapter, you will gain insight into the fundamentals of human anatomy and--just as importantly--its relevance to actual clinical practice. Clinical Anatomy features an intuitive body region organization, which is consistent with the common instructional approach of medical gross anatomy courses. No other guide offers you the opportunity to interact with clinical conditions on a level that so closely approximates clinical practice. FEATURES A rigorous, case-based approach helps you master the basics of anatomy and apply what you have learned to real-world clinical scenarios 50 clinical cases include the patient complaint, relevant findings of the physical examination, and the signs and symptoms of related clinical problems More than 250 full-color ANATOMICAL AND CLINICAL images Definitions of clinical terms presented WITH each case Instructive overview of the nervous system in the first chapter Logical body region organization Chapter-ending USMLE-type (clinical-vignette) review questions Helpful appendices feature a comprehensive list of clinical terms (referenced by case) and explanations of the correct answers for the review questions

male pelvic anatomy front view: *Oxford Textbook of Fundamentals of Surgery* William E. G. Thomas, Malcolm W. R. Reed, Michael G. Wyatt, 2016 A definitive, accessible, and reliable resource which provides a solid foundation of the knowledge and basic science needed to hone all of the core surgical skills used in surgical settings. Presented in a clear and accessible way it addresses the

cross-specialty aspects of surgery applicable to all trainees.

male pelvic anatomy front view: The Pelvic Girdle Diane G. Lee, 2011-10-28 The Pelvic Girdle continues to provide the busy clinician with the latest evidence and clinical tools/knowledge to immediately impact and enhance daily practice for the management of lumbopelvic-hip pain and disability. This fourth edition has changed fundamentally in presentation and content to provide the clinician with the evidence and clinical tools for effective practice. The new model presented in this edition - The Integrated Systems Model and the Clinical Puzzle - co-developed by Diane Lee & Linda-Joy Lee, facilitates effective clinical reasoning, hypothesis development and prescriptive treatment. It is highly unlikely that there will ever be enough research evidence to meet the needs of a clinician who is faced with patients presenting with a wide and variable range of single and multiple impairments every day. Clinical expertise (knowing how to do the right thing at the right time) comes from disciplined, reflective practice and it is hoped that this text will help more clinicians become expert in this field. - Presents an evidence-based approach to the examination, diagnosis and treatment of the lumbopelvic region - Easy to read and clinician friendly - Demonstrates how clinicians can translate knowledge derived from scientific research into clinical practice and also use knowledge gained from clinical practice to evaluate the relevance of the scientific research - Highly illustrated descriptions of tests and techniques for practice - The author team - Diane Lee, Linda-Joy Lee and Andry Vleeming - all have international reputations as clinicians and researchers - Book now available in full colour online! - Website! Log on to www.thepelvicgirdle.com and use your unique PIN code from inside the book to unlock the following: - Over 240 tests and techniques video clips demonstrating the clinical application of The Integrated Systems Model - Full colour e-book - Further case studies - Historical perspectives and the evolution of myths

male pelvic anatomy front view: Diseases of the Abdomen and Pelvis 2018-2021 Juerg Hodler, Rahel A. Kubik-Huch, Gustav K. von Schulthess, 2018-03-20 This open access book deals with imaging of the abdomen and pelvis, an area that has seen considerable advances over the past several years, driven by clinical as well as technological developments. The respective chapters, written by internationally respected experts in their fields, focus on imaging diagnosis and interventional therapies in abdominal and pelvic disease; they cover all relevant imaging modalities, including magnetic resonance imaging, computed tomography, and positron emission tomography. As such, the book offers a comprehensive review of the state of the art in imaging of the abdomen and pelvis. It will be of interest to general radiologists, radiology residents, interventional radiologists, and clinicians from other specialties who want to update their knowledge in this area.

male pelvic anatomy front view: Pelvic Pain Explained Stephanie A. Prendergast, Elizabeth H. Akincilar, 2017-11-28 Pelvic pain is more ubiquitous than most people think and yet many suffer in silence because they don't know there is help or they are too embarrassed to seek it. This book looks at the variety of problems that can lead to pelvic pain, and how to address the issues when they arise.

male pelvic anatomy front view: The Pelvis Enrico Marani, Wijnand F.R.M. Koch, 2014-02-13 This book offers a critical review of the pelvic sciences—past, present and future—from an anatomical and physiological perspective and is intended for researchers, medical practitioners and paramedical therapists in the fields of urology, gynecology and obstetrics, proctology, physiotherapy, as well as for patients. The book starts with a “construction plan” of the pelvis and shows its structural consequences. The historical background of pelvic studies proceeds from medieval and early Italian models to the definitive understanding of the pelvic anatomy in the Seventeenth century. During these eras of pelvic research, concepts and approaches developed that are illustrated with examples from comparative anatomy and from mutations, also with regard to the biomechanics of pelvic structures. Perceptions of the pelvis as an important element in sexual arousal and mating conduct are discussed, as well as attitudes to circumcision, castration and other mutilations, in its anthropological, social context. The anatomy and physiology of the pelvic wall and its organs as well as the development of these pelvic organs are covered as a prerequisite to

understanding, for example, the spread of pelvic carcinoma and male and female bladder muscle function. Connective pelvic tissue is examined in its reinforcing capacity for pelvic structures, but also as a “hiding place” for infections. Innervations and reflexes relayed through the pelvic nerves are discussed in order to explain incontinence, sphincter function and the control of smooth and striated muscles in the pelvis. Catheters and drugs acting on pelvic function are described, and a critical review of alternative clinical methods for treating pelvic dysfunctions is provided.

male pelvic anatomy front view: Vaginal Surgery for Incontinence and Prolapse Philippe E. Zimmern, Francois Haab, Christopher R. Chapple, 2014-12-13 This book provides the most up-to-date and comprehensive information on vaginal anatomy and physiology. It offers practical guidelines for office evaluation of incontinence and prolapse, and a series of detailed chapters on reconstructive procedures for urinary incontinence, fecal incontinence and prolapse. There are 120 illustrations to enhance the text. This book is for urological and gynecological surgeons involved in training or currently delivering surgical care to women with pelvic floor dysfunction. It succeeds in bringing together established and new practices in this fast emerging field.

male pelvic anatomy front view: Diagnostic Ultrasound: Abdomen and Pelvis E-Book Aya Kamaya, Jade Wong-You-Cheong, 2021-10-08 Develop a solid understanding of ultrasound of the abdomen and pelvis with this practical, point-of-care reference in the popular Diagnostic Ultrasound series. Written by leading experts in the field, the second edition of Diagnostic Ultrasound: Abdomen and Pelvis offers detailed, clinically oriented coverage of ultrasound imaging of this complex area and includes illustrated and written correlation between ultrasound findings and other modalities. The most comprehensive reference in its field, this image-rich resource helps you achieve an accurate ultrasound diagnosis for every patient. - Features nearly 15 new chapters that detail updated diagnoses, new terminology, new methodology, new criteria and guidelines, a new generation of scanners, and more - Includes 2,500 high-quality images including grayscale, color, power, and spectral (pulsed) Doppler imaging in each chapter and, when applicable, contrast-enhanced ultrasound; plus new videos and animations online - Discusses new polycystic ovary syndrome (PCOS) criteria, updated pancreatic cyst guidelines, new ovarian cysts recommendations, shear wave elastography for liver fibrosis, and more - Correlates ultrasound findings with CT and MR for improved understanding of disease processes and how ultrasound complements other modalities for a given disease - Covers cutting-edge ultrasound techniques, including microbubble contrast and contrast-enhanced US (CEUS) for liver imaging - Contains time-saving reference features such as succinct and bulleted text, a variety of test data tables, key facts in each chapter, annotated images, and an extensive index

male pelvic anatomy front view: Principles of Gynecologic Oncology Surgery E-Book Pedro T. Ramirez, Michael Frumovitz, Nadeem R. Abu-Rustum, 2018-07-01 With an emphasis on a practical, how-to approach, this comprehensive text addresses the most important and commonly performed procedures in gynecologic oncology surgery today. Written by leaders in the field, Principles of Gynecologic Oncology Surgery clearly describes the critical steps for each procedure, provides up-to-date information on the recent literature, and includes high-quality illustrations of anatomy and technique. - Covers hot topics such as Enhanced Recovery After Surgery (ERAS), sentinel lymph node mapping, and minimally invasive surgery (robotic surgery, advanced laparoscopic surgery, and single site surgery). - Includes expert coverage of reconstructive surgery, colorectal surgery, urology, and vascular surgery, each written by surgeon leaders in that particular field. - Addresses the diagnosis, management and prevention of surgical complications.

male pelvic anatomy front view: Imaging Pelvic Floor Disorders Clive I. Bartram, John O.L. DeLancey, 2014-03-12 This book represents a landmark in the development of an imaging subspecialty that crosses the clinical boundaries of urogynaecology and coloproctology. It is the first text to consider the imaging of all pelvic floor disorders, addressing in depth both urinary and faecal incontinence and the various forms of prolapse. The book begins with a magnetic resonance-based review of the anatomy of the pelvic floor and an overview of how it functions; detailed chapters on investigation and treatment then follow, from both a clinical and a radiological perspective.

male pelvic anatomy front view: Netter's Correlative Imaging: Abdominal and Pelvic Anatomy e-Book Drew A. Torigian, Mary Kitazono Hammell, 2012-12-11 2013 BMA Medical Book Awards Highly Commended in Radiology! Visualize normal anatomy of the abdomen and pelvis like never before with Netter's Correlative Imaging: Abdominal and Pelvic Anatomy. This outstanding radiology reference from Dr. Drew A. Torigian and Dr. Mary Kitazono Hammell features beautiful and instructive Netter paintings and illustrated cross-sections created in the Netter style, presented side by side with high-quality patient MR images to help you envision and review both gastrointestinal and genitourinary anatomy section by section. View organs, vessels, and peritoneal anatomy through MR, MRA, MRV, and MRCP imaging in a variety of planes, complemented with a detailed illustration of each slice done in the instructional and aesthetic Netter style. Find anatomical landmarks quickly and easily through comprehensive labeling and concise text highlighting key points related to the illustration and image pairings. Correlate patient data to idealized normal anatomy, always in the same view with the same labeling system. Access NetterReference.com where you can quickly and simultaneously scroll through the book's images and illustrations.

male pelvic anatomy front view: Clinical Anatomy of the Pelvic Floor Helga Fritsch, A. Lienemann, Erich Brenner, Barbara Ludwikowski, 2012-12-06 Since a clear understanding of the pelvic floor region is crucial for both male and female pelvic surgery and for fundamental mechanisms of urogenital and/or ano-rectal dysfunction and treatment, the authors present a morphological concept that is in accordance with actual clinical concepts. The reinterpreted anatomical concept is compared to classical morphological ideas and what is most important to functional considerations.

male pelvic anatomy front view: *Fractures of the Acetabulum* E. Letournel, R. Judet, 2013-06-29 It has been a pleasure to comply with requests to publish this book in English. During the intervening years, there has been little to add to our views as to the best management of acetabular fractures, but an additional chapter has been incorporated comprising recent findings in our patients and slight changes in emphasis on the indications for operations. Additionally, having recognised that one of the greatest difficulties in this method of treatment lies in the pre-operative assessment of the standard radiographs, we have prepared a short series of radiographs which the reader may find advantageous for study. We are grateful to Mr. Reginald Eison who has translated and revised the French edition. Considerable alteration of the text and the general presentation was necessary in order to make the material palatable in English. Our thanks are due to our new publishers, Springer-Verlag, for their keen interest and skill. E. LETOURNEL R. JUDET Preface to the French Edition It is a long time since we first attempted surgical treatment of fractures of the acetabulum accompanied by displacement, with the aim of restoring perfect articulation. Such treatment demands an exact reconstitution of the anatomy of the acetabulum and pelvic bone. This volume comprises an account of our efforts to assess the place of open reduction and internal fixation of displaced fractures of the acetabulum. The principal aim is simple: the perfect restoration of the articular surface and the associated bony architecture.

male pelvic anatomy front view: Urogynecology and Reconstructive Pelvic Surgery E-Book Mark D. Walters, Mickey M. Karram, 2006-10-10 Edited and authored by some of the most respected figures in the field, this newly revised book is your comprehensive guide to all areas of urogynecology, including urinary and fecal incontinence, urodynamic testing, management of genuine stress incontinence, pelvic organ prolapse, overactive bladder, and much more. Uniquely organized to reflect a physician's decision-making process, this practical, clinically oriented text moves from basic concepts through to clinical and urodynamic evaluation, management, and treatment. Inside, you'll find evidence-based assessments of appropriate therapies, along with algorithmic approaches to common complaints, and clear surgical illustrations. Exclusive to the third edition is a section addressing painful and irritative voiding disorders, including overactive bladder, as well as 20 new case presentations that offer opinions from the leading experts in urogynecology and urology. Features step-by-step instructions for urodynamic testing. Addresses all urogynecologic

disorders, including genuine stress incontinence · pelvic organ prolapse · defecation disorders · painful and irritative voiding disorders · and specific conditions such as urinary tract infection. Presents vital information on urethral injections, covering the newest treatment options available. Examines the use of autologous materials and mesh in reconstructive pelvic surgery. Uses over 300 crisp illustrations to illuminate every detail. Contains a new section on painful and irritative voiding disorders, including a discussion of overactive bladder and the latest treatment options available. Discusses urodynamics and the most up-to-date testing available for urethral sphincteric function. Features 20 all new case presentations with expert commentary.

male pelvic anatomy front view: Workbook for Bontrager's Textbook of Radiographic Positioning and Related Anatomy - E-Book John Lampignano, Leslie E. Kendrick, 2017-02-14 Master radiographic positioning and produce quality radiographs! Bontrager's Workbook for Textbook of Radiographic Positioning and Related Anatomy, 9th Edition offers opportunities for application to enhance your understanding and retention. This companion Workbook supports and complements Lampignano and Kendrick's text with a wide variety of exercises including situational questions, laboratory activities, self-evaluation tests, and film critique questions, which describe an improperly positioned radiograph then ask what corrections need to be made to improve the image. A wide variety of exercises include questions on anatomy, positioning critique, and image evaluation, with answers at the end of the workbook, to reinforce concepts and assess learning. Situational questions describe clinical scenarios then ask a related question that requires you to think through and apply positioning info to specific clinical examples. Chapter objectives provide a checklist for completing the workbook activities. Film critique questions describe an improperly positioned radiograph then ask what corrections need to be made to improve the image, preparing you to evaluate the quality of radiographs you take in the clinical setting. Laboratory exercises provide hands-on experience performing radiographs using phantoms, evaluating the images, and practicing positioning. Self-tests at the end of chapters help you assess your learning with multiple choice, labeling, short answer, matching, and true/false questions. Answers are provided on the Evolve site. NEW! Updated content matches the revisions to the textbook, supporting and promoting understanding of complex concepts. NEW and UPDATED! Stronger focus on computed and digital radiography, with images from the newest equipment to accompany related questions, prepares you for the boards and clinical success.

male pelvic anatomy front view: Netter's Correlative Imaging: Abdominal and Pelvic Anatomy Drew A. Torigian, MD, MA, Mary Kitazono Hammell, 2012-10-30 2013 BMA Medical Book Awards Highly Commended in Radiology! Visualize normal anatomy of the abdomen and pelvis like never before with Netter's Correlative Imaging: Abdominal and Pelvic Anatomy. This outstanding radiology reference from Dr. Drew A. Torigian and Dr. Mary Kitazono Hammell features beautiful and instructive Netter paintings and illustrated cross-sections created in the Netter style, presented side by side with high-quality patient MR images to help you envision and review both gastrointestinal and genitourinary anatomy section by section. View organs, vessels, and peritoneal anatomy through MR, MRA, MRV, and MRCP imaging in a variety of planes, complemented with a detailed illustration of each slice done in the instructional and aesthetic Netter style. Find anatomical landmarks quickly and easily through comprehensive labeling and concise text highlighting key points related to the illustration and image pairings. Correlate patient data to idealized normal anatomy, always in the same view with the same labeling system. Access NetterReference.com where you can quickly and simultaneously scroll through the book's images and illustrations.

male pelvic anatomy front view: Functional Anatomy of the Pelvis and the Sacroiliac Joint John Gibbons, 2017-05-30 This illustrated guide provides useful information, techniques, and exercises to help you better understand—and alleviate—pelvic pain This step-by-step guide for assessing the pelvis and sacroiliac joint explores all aspects of this crucial area of the body and how it links within the kinetic chain system. A registered sports osteopath who specializes in the treatment and rehabilitation of sport-related injuries, John Gibbons provides detailed information about how to recognize pain and dysfunctional patterns that arise from the pelvic girdle, in addition

to offering techniques that correct these impaired patterns and functional exercises that promote recovery. He also addresses such key issues as: • The walking/gait cycle and its relationship to the pelvis • Leg length discrepancy and its relationship to the kinetic chain and the pelvis • The laws of spinal mechanics • Sacroiliac joint screening • The role of the glutes, psoas, rectus femoris, and other muscles, and what happens to the position of the pelvis if these soft tissues become shortened Complete with illustrations, photographs, and an appendix for quick reference, *Functional Anatomy of the Pelvis and the Sacroiliac* is an essential text for practitioners, students, and anyone who wants to understand pelvic pain and what they can do about it.

male pelvic anatomy front view: *Sacroiliac Pain* Deborah B. Riczo, 2018 Learn how to address sacroiliac pain through a simple approach that focuses on muscle imbalances and weakness. This book provides basic education, screening guidelines, and exercises for those affected by sacroiliac dysfunction. It introduces the Pelvic Girdle Musculoskeletal MethodSM, a program that empowers individuals to monitor their symptoms and address them with exercises that focus on muscle imbalances and weakness, helping to improve day-to-day functioning and overall quality of life. Includes access to online videos demonstrating exercises as well as an exercise planner for logging workouts. -- Amazon.com.

male pelvic anatomy front view: Atlas of Pelvic Anatomy and Gynecologic Surgery E-Book Michael S. Baggish, Mickey M. Karram, 2020-10-01 Combining detailed descriptions of pelvic anatomy with easy-to-follow instructions for gynecologic procedures, *Atlas of Pelvic Anatomy and Gynecologic Surgery*, 5th Edition, is a comprehensive, up-to-date atlas that reflects current practices in this fast-changing field. Pelvic anatomy and surgical operations are depicted through full-color anatomic drawings, correlative surgical artwork with step-by-step photographs, and computer-assisted hybrid photo illustrations. Complete coverage of both conventional and endoscopic surgeries helps you master the full spectrum of surgical procedures. - Covers all frequently performed gynecologic operations including laparotomy, laparoscopic, robotic, hysteroscopic, vaginal, vulvar, and cystoscopic procedures. - Includes expanded sections on gender reassignment surgery and vulvar and cervical surgery, as well as a new chapter devoted to laparoscopic techniques. - Contains a revised anatomic section with updated figures, plus high-quality artwork and clinical photographs throughout—now entirely in full color. - Features numerous videos of surgeries and cadaver dissection. - Ideal for practicing obstetricians-gynecologists, obstetrics-gynecology residents, general surgeons, subspecialists, nurses, and medical students with an interest in gynecology. - Enhanced eBook version included with purchase, which allows you to access all of the text, figures, and references from the book on a variety of devices.

male pelvic anatomy front view: Applied anatomy Gwilym George Davis, 1916

male pelvic anatomy front view: The Immortal Life of Henrietta Lacks Rebecca Skloot, 2010-02-02 #1 NEW YORK TIMES BESTSELLER • “The story of modern medicine and bioethics—and, indeed, race relations—is refracted beautifully, and movingly.”—Entertainment Weekly NOW A MAJOR MOTION PICTURE FROM HBO® STARRING OPRAH WINFREY AND ROSE BYRNE • ONE OF THE “MOST INFLUENTIAL” (CNN), “DEFINING” (LITHUB), AND “BEST” (THE PHILADELPHIA INQUIRER) BOOKS OF THE DECADE • ONE OF ESSENCE’S 50 MOST IMPACTFUL BLACK BOOKS OF THE PAST 50 YEARS • WINNER OF THE CHICAGO TRIBUNE HEARTLAND PRIZE FOR NONFICTION NAMED ONE OF THE BEST BOOKS OF THE YEAR BY The New York Times Book Review • Entertainment Weekly • O: The Oprah Magazine • NPR • Financial Times • New York • Independent (U.K.) • Times (U.K.) • Publishers Weekly • Library Journal • Kirkus Reviews • Booklist • Globe and Mail Her name was Henrietta Lacks, but scientists know her as HeLa. She was a poor Southern tobacco farmer who worked the same land as her slave ancestors, yet her cells—taken without her knowledge—became one of the most important tools in medicine: The first “immortal” human cells grown in culture, which are still alive today, though she has been dead for more than sixty years. HeLa cells were vital for developing the polio vaccine; uncovered secrets of cancer, viruses, and the atom bomb’s effects; helped lead to important advances like in

vitro fertilization, cloning, and gene mapping; and have been bought and sold by the billions. Yet Henrietta Lacks remains virtually unknown, buried in an unmarked grave. Henrietta's family did not learn of her "immortality" until more than twenty years after her death, when scientists investigating HeLa began using her husband and children in research without informed consent. And though the cells had launched a multimillion-dollar industry that sells human biological materials, her family never saw any of the profits. As Rebecca Skloot so brilliantly shows, the story of the Lacks family—past and present—is inextricably connected to the dark history of experimentation on African Americans, the birth of bioethics, and the legal battles over whether we control the stuff we are made of. Over the decade it took to uncover this story, Rebecca became enmeshed in the lives of the Lacks family—especially Henrietta's daughter Deborah. Deborah was consumed with questions: Had scientists cloned her mother? Had they killed her to harvest her cells? And if her mother was so important to medicine, why couldn't her children afford health insurance? Intimate in feeling, astonishing in scope, and impossible to put down, *The Immortal Life of Henrietta Lacks* captures the beauty and drama of scientific discovery, as well as its human consequences.

male pelvic anatomy front view: [Textbook of Radiographic Positioning & Related Anatomy - Pageburst E-Book on VitalSource](#) Kenneth L Bontrager, John Lampignano, 2013-02-08 Lists and definitions of the most common pathologies likely to be encountered during specific procedures helps you understand the whole patient and produce radiographs that will make diagnosis easier for the physician. Labeled radiographs identify key radiographic anatomy and landmarks to help you determine if you have captured the correct diagnostic information on your images. Evaluation Criteria for each projection provide standards for evaluating the quality of each radiograph and help you produce the highest quality images. Clinical Indications sections explain why a projection is needed or what pathology is demonstrated to give you a better understanding of the reasoning behind each projection. Increased emphasis on digital radiography keeps you up to date with the most recent advances in technology. Completely updated content offers expanded coverage of important concepts such as, digital imaging systems, updated CT information and AART exam requirements. More CT procedures with related sectional images, especially for areas such as skull and facial bones, reflect the shift in the field from conventional radiography to CT. Updated art visually demonstrates the latest concepts and procedures with approximately 500 new positioning photos and 150 updated radiographic images. Additional critique images provide valuable experience analyzing images to prepare you to evaluate your own images in the practice environment. Updated Technique and Dose boxes reflect the higher kV now recommended for computed and digital radiography. Imaging Wisely program information from ASRT provides protocols to minimize radiation exposure during digital procedures. The latest standards for computed radiography and digital radiography (CR/DR) from the American Association of Physicists in Medicine ensures you are current with today's procedures and modalities.

male,female man,woman -

malefemale— malefemale male

-

"sigma male" 2010 Theodore Robert Beale Vox Day ...

Ao Wang Quanming Liu ...

Ao Wang Quanming Liu JIMR A Study on Male Masturbation Duration Assisted by Masturbat... ...

omega beta alpha ABO ...

ABO[AB0]Alpha[Omega, Beta]alpha[omega]beta ...

[cis-gender] [trans-gender] “ ” ...

[honeyselect2] 2011 1 ...

“”“”? - [] ...

[Fuck][Cunt] - []
[] She is a cunt cause she has a cunt. [] cunt nigger
faggot [] ...

D-Sub[DB9][DB15][DB25] ...
DB9[DB15][DB25]D-Sub[DB9][9][DB15][15][DB25][25] [DB]
...

[]? - []
for example: boy;girl male;female Mr;Mrs ([];Miss[] for example []
Pearl milk tea,rosetaste [] Orange & ...

male,female[man,woman] - []
male[female]—— male[female] [male]
...

[] - []
“”[sigma male] 2010[] Theodore Robert
Beale[]Vox Day[] ...

[] Ao Wang[Quanming Liu] ...
[] Ao Wang[Quanming Liu] [] JIMR [] A Study on Male
Masturbation Duration Assisted by Masturbat... [] ...

[]omega[]beta[]alpha[ABO] ...
ABO[AB0]Alpha[Omega, Beta]alpha[omega]beta ...

[] - []
[] [cis-gender] [] [trans-gender] “ ” ...

[]honeyselect2[] - []
2011 1 ...

“”“”“”? -

...

FuckCunt -

She is a cunt cause she has a cunt. cunt nigger
faggot ...

D-SubDB9DB15DB25 ...

DB9DB15DB25D-SubDB99DB1515DB2525 DB
“HD” ...

? -

for example: boy;girl male;female Mr;Mrs (;Miss for example
Pearl milk tea,rosetaste Orange & Oolong tea ...

[Back to Home](#)